WISTAR INSTITUTE OF ANATOMY AND BIOLOGY, PHILADELPHIA. CATALOGUE OF THE ANATOMICAL MUSEUM, UNIV. OF PA. REPORT.





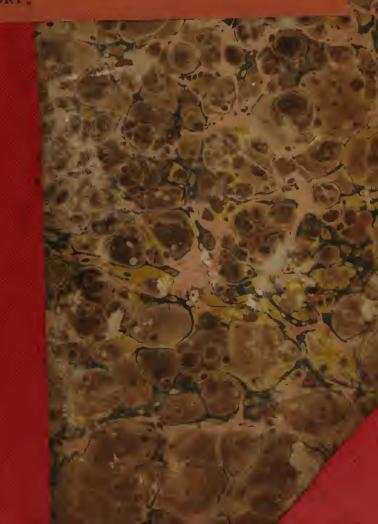

Wistar Institute of Anatomy and Biology,
Philadelphia CATALOGUE

OF

THE ANATOMICAL MUSEUM

OF THE

UNIVERSITY OF PENNSYLVANIA,

WITH

A REPORT

TO THE

MUSEUM COMMITTEE OF THE TRUSTEES.

NOVEMBER, 1832.

BY W. E. HORNER,

PROFESSOR OF ANATOMY.

SECOND EDITION.

PHILADELPHIA:

PRINTED BY LYDIA R. BAILEY, no. 26 North Fifth Street. 1832.

QS W819c 1802

Film 7432 Items

PREFACE TO THE SECOND EDITION.

THE foundation of the Anatomical Museum was laid by the liberality of the Widow of the late Professor Wistar. This lady, on the death of her husband, January 22d, 1818, recollecting the extreme interest which he had always taken, but more particularly in the latter period of his life, for the advancement of his Chair, and for extending in every way the facilities of Anatomical Instruction, felt convinced, that if, in the sickness which terminated his life, a rational interval had occurred, he certainly would have employed it in making a bequest of his preparations to the University. She therefore determined to manifest, both her affection for the memory of her lamented husband, and the interest which she had in the scene of his labours, by purchasing at her own expense, and presenting to the University, his collection. This was accordingly done.

Dr. Wistar's cabinet consisted principally in a very fine series of dried preparations of the sanguiferous and lymphatic systems, of corrosions, and of models in wood. The preparations of the lymphatics are, for the most part, from the school of the celebrated Mascagni, having been imported from Italy about the year 1812, and are superior to the most approved that I have seen, either in England, Holland, or France. Some very fine lymphatic preparations are, however, of domestic origin. The models of wood were executed by Mr. Rush, a distinguished carver of this city.

In the year 1824, the Managers of the Pennsylvania Hospital, with a liberality which has met with the highest commendation, gave to the University their Anatomical Cabinet, consisting in preparations—in models of wax made by Dr. Chovet—and in plaster casts and crayon drawings, which were originally sent to this country by Dr. Fothergill, of London, in 1762.

With this foundation, it has been the unceasing care of the Professorship of Anatomy, to extend and to improve the Anatomical Museum. The unrivalled accommodations of the present Medical Hall, and the extent of the room allotted to the Museum, being fifty feet square, have afforded a strong incentive and a great opportunity for exertion. A new and numerous class of wet preparations, forming now the body of the Museum, has been made, and includes a very large number of the most interesting specimens of Morbid Anatomy and of minute structure. The variety of preparations illustrating the several topics of Human Anatomy, is so extensive, that it would be extremely difficult to introduce them all by demonstration into a course of lectures; and it is confidently believed, that this Museum, in surpassing the majority of European and American cabinets in extent, yields to none in any part of the world in the comparative value, finish, and utility of its specimens.

W. E. H.

REPORT

On the State of the Anatomical Museum, November, 1832.

GENTLEMEN,-

Since the printed Report and Catalogue of June 30th, 1824, the undersigned has from time to time communicated to your Committee a detail of the progressive state of the Anatomical Museum, under an application of the funds for its increase and preservation. The acquisitions of leading interest, may be enumerated under the heads of wet preparations—a numerous series of crayon drawings by Mr. Titian Peale, for illustrating minute structure—a small geological and mineralogical cabinet obtained from Germany—a cabinet of entymology of about fifteen hundred species of insects, and some very valuable anatomical books, one of which is the Anatomia Magna of the celebrated Mascagni, excepting the last fasciculus, and another, the Tabulæ Anatomico-Chirurgiæ of Professor Bujalsky of St. Petersburgh, presented by its learned author. There are also many other subordinate acquisitions, which are stated in the catalogue. The aggregate increase has been very considerable, and may be easily ascertained by comparing the last and the present catalogue.

In explanation of this catalogue, it may be stated that the plan adopted for the Museum, divides it into several classes of preparations and specimens, each class, excepting the first, being indicated by its appropriate letter.

It has been an object to keep these several kinds of preparations perfectly distinct from each other, both in their locality and in their classification, yet a blending of them has occasionally been resorted to, as the most simple plan of illustrating particular structures.

In the catalogue, the number of the preparation, and its class, are placed in the first column, the name of the

preparation in the second, and the donor's or preparer's name in the third. The latter represents the name in full or by initials, thus:

W. stands for Wistar,
P. "for Physick,
P. H. "for Pennsylvania Hospital,
J. "for James,
H. "for Horner.

{ This mark relates to preparations which have been sawed into two or more pieces. Sometimes the same number is put upon the several pieces, sometimes consecutive numbers.

A great difficulty with every anatomist having a cabinet of magnitude, is the numbering of preparations in such a way, that he may introduce fresh articles, so as to harmonize both in their positions and numbers with their congeners. The following plan has, after several years experience, been found to answer. For example, in the class A., many preparations intervene between the primary Nos. 12 and 13, and they are introduced without confusion by adopting fractional signs, as 12-1, 12-2, 12-3, 12-4, 12-5, &c. From this it is evident that a thousand preparations may subsequently come in between 12 and 13. without ever disturbing the present catalogue. It also adds inconsiderably to the complexity of the plan, to subjoin a fraction to a fraction as 12-1-1, 12-1-2, 12-1-3, 12-1-4, 12-1-5, 12-1-20, 12-1-100, &c., so that a preparation, let it be added at the most distant interval of time, need never be separated either in number or position from its congeners. For the want of some such method, the necessity is very common in growing collections, of altering the numbers of preparations every few years.

All which is respectfully submitted, by

W. E. HORNER,
Professor of Anatomy.

To Messrs. James Gibson,
Edward S. Burd,
James S. Smith,

W. E. HORNER,
Professor of Anatomy.

Committee on Wistar
Museum.

CONTENTS.

| Blood, 11 Blood-vessels, (dried) 34 Bones, and their diseases and accidents, 40 Bones, descriptive anatomy, 43 C. Circulation, organs of, | | | D | | | | |
|--|-------------------------|----------|-----------|----------------|-----|---|-------|
| Blood, | | | В. | | | | Page. |
| Bones, and their diseases and accidents, 12 Bones, descriptive anatomy, 40 Bones, diseased, 43 C. Circulation, organs of, 14 Conception and pregnancy, organs of, 24 Crania, national and individual peculiarities of, - 41 Calculi, urinary, biliary, and salivary, 47 Comparative anatomy, 36 Corrosions, 36 D. Digestion, organs of, 37 Dried preparations, 29 Ear, 29 Ear, 29 Encephalon, 20 Generation, male organs of, 21 Generation, female organs of, 23 H. | Blood, - | _ | - | - | - | - | |
| Bones, and their diseases and accidents, 12 Bones, descriptive anatomy, 40 Bones, diseased, 43 C. Circulation, organs of, 14 Conception and pregnancy, organs of, 24 Crania, national and individual peculiarities of, - 41 Calculi, urinary, biliary, and salivary, 47 Comparative anatomy, 36 Corrosions, 36 D. Digestion, organs of, 37 Dried preparations, 29 Ear, 29 Ear, 29 Encephalon, 20 Generation, male organs of, 21 Generation, female organs of, 23 H. | Blood-vessels, (dried) | | - | - | - | - | 34 |
| Bones, descriptive anatomy, 40 Bones, diseased, 43 C. Circulation, organs of, 14 Conception and pregnancy, organs of, 24 Crania, national and individual peculiarities of, - 41 Calculi, urinary, biliary, and salivary, 47 Comparative anatomy, 36 Corrosions, 36 D. Digestion, organs of, 17 Dried preparations, 21 Emunctories, 28 Ear, 28 Ear, 29 Encephalon, 27 G. Generation, male organs of, 23 Generation, female organs of, 23 H. | | | acciden | ts, | - | - | 12 |
| C. Circulation, organs of, - - - - - - - - - | | | | _ | - | - | 40 |
| C. Circulation, organs of, 14 Conception and pregnancy, organs of, - 24 Crania, national and individual peculiarities of, - 41 Calculi, urinary, biliary, and salivary, 47 Comparative anatomy, 36 Corrosions, 36 D. Digestion, organs of, 33 E. Emunctories, 28 Ear, 28 Ear, 29 Encephalon, 29 G. Generation, male organs of, 21 Generation, female organs of, 21 Generation, female organs of, 23 H. | | - | _ | _ | | - | 43 |
| Circulation, organs of, | , | | ~ | | | | |
| Conception and pregnancy, organs of, Crania, national and individual peculiarities of, Calculi, urinary, biliary, and salivary, Comparative anatomy, Corrosions, D. Digestion, organs of, Dried preparations, E. Emunctories, Emunctories, Grania, national and individual peculiarities of, D. D. Digestion, organs of, E. Corrosions, Corro | | | C. | | | | |
| Crania, national and individual peculiarities of, Calculi, urinary, biliary, and salivary, Comparative anatomy, Corrosions, D. Digestion, organs of, E. Emunctories, Emunctories, Carrosions, | Circulation, organs of | , | | - | - | - | 14 |
| Calculi, urinary, biliary, and salivary, 47 Comparative anatomy, 49 Corrosions, 36 D. Digestion, organs of, 17 Dried preparations, 21 Expe, 28 Ear, 29 Encephalon, 27 G. Generation, male organs of, 21 Generation, female organs of, 23 H. | Conception and pregn | ancy, or | rgans of, | | - | - | 24 |
| Comparative anatomy, 49 Corrosions, 36 D. Digestion, organs of, 17 Dried preparations, 33 E. Emunctories, 21 Eye, 28 Ear, 29 Encephalon, 27 G. Generation, male organs of, 21 Generation, female organs of, 23 H. | Crania, national and i | ndividu | al peculi | arities | of, | ~ | 41 |
| Comparative anatomy, 49 Corrosions, 36 D. Digestion, organs of, 17 Dried preparations, 33 E. Emunctories, 21 Eye, 28 Ear, 29 Encephalon, 27 G. Generation, male organs of, 21 Generation, female organs of, 23 H. | Calculi, urinary, bilia | ry, and | salivary | ⁷ , | - | | 47 |
| D. Digestion, organs of, - - - 36 | | | - | - | - | - | 49 |
| Digestion, organs of, 17 Dried preparations, 33 E. Emunctories, 21 Eye, 28 Ear, 29 Encephalon, 27 G. Generation, male organs of, 21 Generation, female organs of, 23 H. | | - | - | - | - | - | 36 |
| Digestion, organs of, 17 Dried preparations, 33 E. Emunctories, 21 Eye, 28 Ear, 29 Encephalon, 27 G. Generation, male organs of, 21 Generation, female organs of, 23 H. | · · | | n | | | | |
| Dried preparations, | | | D. | | | | |
| E. Emunctories, 21 Eye, 28 Ear, 29 Encephalon, 27 G. Generation, male organs of, 21 Generation, female organs of, 23 H. | | | - | - | - | ~ | |
| Emunctories, 21 Eye, 28 Ear, 29 Encephalon, 27 G. Generation, male organs of, 21 Generation, female organs of, 23 H. | Dried preparations, | | - | - | - | ~ | 33 |
| Emunctories, 21 Eye, 28 Ear, 29 Encephalon, 27 G. Generation, male organs of, 21 Generation, female organs of, 23 H. | | | E. | | | | |
| Eye, 28 Ear, 29 Encephalon, 27 G. Generation, male organs of, 21 Generation, female organs of, 23 H. | | | 12. | | | | 0.1 |
| Ear, 29 Encephalon, 27 G. Generation, male organs of, 21 Generation, female organs of, 23 H. | · · | - | - | - | - | - | |
| Generation, male organs of, Generation, female organs of, H. | | - | - | - | - | ~ | |
| G. Generation, male organs of, Generation, female organs of, H. | | - | - | - | - | - | |
| Generation, male organs of, Generation, female organs of, H. | Encephalon, | - | - | - | - | - | 27 |
| Generation, male organs of, Generation, female organs of, H. | | | G. | | | | |
| Generation, female organs of, H. | O C waste and | | | | | | 21 |
| H. | | | | - | - | - | |
| | Generation, iemale or | gans oi, | • | - | - | | 200 |
| Hernia, 30 | | | H. | | | | |
| | Hernia | *** | - | - | - | - | 30 |

viii

Contents.

| | | L. | | | | Page. |
|-------------------------|---------|---------------|-----------|------|-----|-------|
| Lymphatics and lacteal | ls, | - | - | - | * | 33 |
| | | $\mathbf{M}.$ | | | | |
| Models, paintings, and | book | s, | - | - | - | 9 |
| Muscles, general anato | mv o | ť. | _ | - | - | 12 |
| Morbid anatomy, misc | allane | ous art | icles in. | an . | - | 30 |
| Miscellaneous articles, | | - | - | - | - | 51 |
| | | N. | | | | |
| Nervous system, gener | ral ana | atomy | of, | - | - | 27 |
| | | _ | _ | - | - 1 | 29 |
| Nose, | | | _ | _ | - | 32 |
| Natural history, | | - | | _ | _ | 49 |
| Do., - | - | - | - | | | |
| | | P. | | | | |
| Paintings, - | - | - | - | | - | 11 |
| | | R. | | | | |
| Respiration, organs of | , | - | - | - | - | 15 |
| • | | S. | | | • | |
| Chin - | _ = | _ | - 0 | ~ | 7 h | 30 |
| Skin, - | | _ | - | | - | 27 |
| Sensation, organs of, | | | | | - | 27 |
| Spinal marrow, | - | _ | | | | |

CATALOGUE.

MODELS, PAINTINGS, AND BOOKS.

| 1 | Male figure, | Wax, by D | r. Chovet | P. H. |
|--------------|----------------------|----------------|------------|----------|
| 2 | Female figure, | do. | do. | do. |
| 3 | Bust of male, | do. | do. | do. |
| 4 | Fœtus in utero, | do. | do. | do. |
| 5 | Fœtus and placenta | , do. | do. | do. |
| 6 | Fœtus on pedestal, | do. | do. | do. |
| 7 | Fœtus dissected, | do. | do. | do. |
| 8 | Female genital orga | ins | | |
| | and kidneys, | do. | do. | do. |
| 9 | Intestines of adult, | | do. | do. |
| 10 | Abdomen, external | lly, of pregn | ant woma | in, |
| | in plaster, prese | nted by Dr. | Fotherg | ill, do. |
| 11 | Abdomen, internal | ly, in plaster | do. | do. |
| 12 | Breech presentation | | | do. |
| 12-1 | | | _ | Wistar. |
| 12-2 | Phrenological bust, | , in plaster, | | Torner. |
| 12-3 | Phrenological divis | ions of crani | um, | do. |
| 12-4 | | ng for murde | rat Ed., C | ast, do. |
| 12-5 | | do. | | |
| 12-6 | Skull of Raphael, | | | do. do. |
| 12-7 | | | | do. do. |
| 12-8 | Do. Hagerty, hur | ig for murde | r at Ed., | do. do. |
| 12— 9 | Do. Heaman, | do. | | do. do. |
| 12-10 | Do. natural idiot | in Germany | , | do. do. |
| 12-11 | Do. showing orga | ins of consci | entious- | , , |
| | ness, | | | do. do. |
| 12-12 | Mask of Cromwell, | • | | do. do. |
| 12-13 | Do. of Pitt, | | | do. do. |
| 12-14 | Do. of Voltaire, | | | do. do. |
| 12-15 | Do. of John Hur | iter, | | do. do. |
| 12-16 | Do. of Sir Isaac N | Newton, | | do. do. |
| 12-17 | Do. a physician o | of Paris, | | do. do. |
| 12-18 | Do. | | | do. do. |
| | В | | | |

| 12-19 | Conve | olutions of brai | n. | Cas | st, Horner. |
|-------|--------|--------------------|-------------|--------------|-------------|
| 13 | Mode | l of interior of b | rain, by R | | |
| 14 | Do. | bases | do. | do. | do. do. |
| 15 | Do. | eye, | 401 | do. | do. do. |
| 16 | Do. | larynx, | | 40. | clay, do. |
| 17 | Do. | do. | | | do. do. |
| | _ | of the thyroid | anntilara | | paper, W. |
| 18 | Do. | | | | |
| 19 | Do. | Chinese foot, | | y, Dr. | Chapman. |
| 19—1 | Do. | male organs of | do. | | w. |
| 00 | T) a | ration, | | | *** |
| 20 | Do. | first row of ca | | | Physick. |
| 01 | Do. | Rush, second row, | | vood, do. | do. |
| 21 | | | uo. | do. | do. |
| 22 | Do. | radius, | | | W. |
| 23 | Do. | sphenoid bone | | do. | ٧٧. |
| 24 | Do. | upper maxilla | ry and pa- | do. | do. |
| 0.5 | D. | late bones, | ad bana | | |
| 25 | Do. | lower turbinat | | do. | Lead, do. |
| 26 | Do. | cellular part o | i etnmola | do. | do. |
| 07 | Da | bone, | | do. | do. |
| 27 | Do. | ethmoid bone | , | do. | do. |
| 28 | Do. | os unguis, | | | |
| 29 | Do. | temporal bone | Ξ, | do. | do. |
| 30 | Do. | labyrinth, | | do. | do. |
| 31 | Do. | external ear, | | | clay, do. |
| 32 | Do. | temporal bone | | | Wax, do. |
| 33 | Do. | bones of tymp | panum, | | do. do. |
| 34 | Painti | ng, crayon, an | atomical, l |)y Pathan | ים מווי |
| 0.5 | | msdike, 1760, | | | |
| 35 | Do. | do. | do. | do. | |
| 36 | Do. | do. | do. | do. | do. |
| 37 | Do. | do. | do. | do. | do. |
| 38 | Do. | do. | do. | do. | do. |
| 39 | Do. | do. | do. | do. | do. |
| 40 | Do. | do. | do. | do. | do. |
| 41 | Do. | do. | do. | do. | do. |
| 42 | Do. | do. | do. | do. | do. |
| 43 | Do. | do. | do. | do. | do. |
| 44 | Do. | do. | do. | do. | do. |
| 45 | Do. | do. | do. | do. | do. |
| 46 | Do. | do. n | nidwifery, | do. | do. |
| 47 | Do. | do. | do. | do. | do. |
| 48 | Do. | do. | do. | do. | do. |
| 49 | Do. | do. | do. | do. | do. |
| 50 | Do. | do. | do. | do. | do. |
| 51 | Do. | do. | do. | do. | do. |
| | | | | | |

| 52 | 751. | : 1 - (C | T3 TT 1 | | | |
|------------|---------|--|-------------|-------|--|--|
| 53 | | oius, bust of, presented by Dr | | | | |
| 54 | Chapma | Chapman, Nathaniel, M. D. do. Dr. G. R. B. Horner. | | | | |
| 55 | Snippen | Shippen, William, M. D. | | | | |
| - | Mascagr | ni, anatomia magna 6 fascicu | 111, | | | |
| 56 | | s tables of the muscles, | W. | | | |
| 57 | | or Bujalsky, surgical anator | | **** | | |
| 50 | the la | rge arteries, presented by th | e Author. | 1829. | | |
| 58 | | drawing of nails and hair, by | | 1830. | | |
| 59 | Do. | cuticle, nails, and hair, | do. | 66 | | |
| 60 | Do. | veins, | do. | 66 | | |
| 61 | Do. | tensor tarsi muscle, | do. | 66 | | |
| 62 | Do. | muscles of eye ball, | do. | 66 | | |
| 63 | Do. | vessels of eye ball, | do. | 66 | | |
| 64 | Do. | glands of Meibomius, | do. | 66 | | |
| 65 | Do. | lachrymal ducts, | do. | 66 | | |
| 66 | Do. | brain, | do. | 66 | | |
| 67 | Do. | spinal marrow, | do. | 66 | | |
| 68 | Do. | nervous ganglion, | do. | • • | | |
| 69 | Do. | sympathetic nerve, the | | 66 | | |
| | - | ginning of, | do. | 66 | | |
| 70 | Do. | nerves of labyrinth, | do. | 66 | | |
| 71 | Do. | nerves of nose, | do. | 66 | | |
| 72 | Do. | papillæ of kidney, | do. | 66 | | |
| 73 | Do. | tubuli uriniferi, | do. | 66 | | |
| 74 | Do. | papillæ of tongue, | do. | 66 | | |
| 75 | Do. | muscles of tongue, | do. | 66 | | |
| 7 6 | Do. | dentition, | do. | 66 | | |
| 77 | Do. | villi of intestines, | do. | 66 | | |
| 78 | Do. | vesiculæ seminales, | do. | | | |
| 7 9 | Do. | testicle, | do. | 66 | | |
| 80 | Do. | descent of testicle, | do. | 66 | | |
| 81 | Do. | lymphatics, | do. | 66 | | |
| 82 | Model o | of muscles of eye ball, by D | r. Goddard, | 1832. | | |
| 83 | Model f | or muscular motion, | Horner. | 66 | | |

Series marked A. consisting principally in wet preparations.

BLOOD.

| А. 1 | Fibrine of blo | od washed, | Horner. |
|---------|----------------|------------|---------|
| 2 | Do. do |). | do. |

| А. 2—1 | Muscle, gastrocnemius, minutely | injected, Horner. | 1827. |
|-----------|---------------------------------|----------------------|-------|
| 2-2 | diaphragm, do. | do. | 66 |
| 23 | | do. | 66 |
| 2-4 | Marasmus of peroneus longus, | do. | 1828. |
| | Double pronator quadratus, | P. H. do. | 1830. |

BONES AND THEIR DISEASES AND ACCIDENTS.

~-----

| А. | | | |
|------|--|----------|-------|
| 3 | Calcined bone, | Horner. | |
| 4 | Do. do. | do. | |
| 5 | Do. do. | do. | |
| 5—1 | Lamellated condition of bone, (Glass Be | ell) do. | 1826. |
| 6 | Bone subjected to acid and earthy part r | | |
| | moved, | do. | |
| 7 | Do. do. | do. | |
| 8 | Do. do. | do. | |
| 8-1 | Internal and external periosteum of fem- | ur | |
| | injected, | do. | 1826. |
| 8-2 | Do. do. tibia, | do. | 66 |
| 8-3 | Do. do. tibia and fibula, | do. | 66 |
| 8-4 | Scapula of pig, fed on madder, | do. | 66 |
| 85 | Do. do. | do. | 66 |
| 86 | Bones of leg, do. do. | do. | 66 |
| 87 | Ossa innominata, do. do. | do. | 66 |
| | Vertebræ, do. do. | do. | 66 |
| 8-9 | Bones of a pig, 5 months after being fed | lon | |
| | madder, | do. | 66 |
| 8-10 | Do. do. | do. | 66 |
| 8-11 | Os humeri and teeth of a fœtal pig, colou | red | |
| | by feeding the mother on madder, | pre- | |
| | sented by Professor Mussey, | | 1830. |
| 9 | Infantile os parietale, minutely injected, | do. | |
| 10 | Do. os occipitis, do. | do. | |
| 11 | Do. bones of forearm, do. | do. | |
| 12 | Do. os femoris, do. | do. | |
| 13 | Do. tibia and fibula, do. | do. | |
| 14 | Do. do. do. do. | do. | |
| 15 | Do. lower extremity, do. | do. | |
| 16 | Do. tibia and fibula, do. | do. | |
| | | | |

| А. | | | | |
|-------|-------------------------------|----------------|---------|-------|
| 16-1 | Fœtal os femoris, minutely | injected, | Horner. | 1826. |
| 162 | Do. tibia, | do. | do. | 66 |
| 16-3 | Do. fibula, | do. | do. | 66 |
| 16-4 | Commencing ossification i | in patella, | do. | 66 |
| 16-5 | Do. | do. | do. | 66 |
| 16-6 | Do. do. | os calcis, | do. | 66 |
| 16-7 | Do. do. | do. | do. | 66 |
| 16-8 | Do. do. | astragalus, | do. | 66 |
| 16-9 | Do. do. | do. | do. | 66 |
| 16-10 | | in lower epip | | |
| | | of femur, | do. | 66 |
| 17 | Fracture of olecranon w | ith ligamen | | |
| | union, | | do. | |
| 18 | External lateral dislocation | | do. | |
| 19 | Fracture of external condyl | | | |
| | with consequent deform | | do. | |
| 20 | Hip joint diseased and cur | | | |
| | ry dislocation, with exfol | liation of the | | |
| | of the femur, | | do. | |
| 21 | Dislocation of os humeri | | | |
| | oblique fracture of the t | | do. | |
| 22 | Dislocation of os humeri is | | | |
| | duction of which was at | | | |
| | ture of the axillary arter | y, and death | | |
| | the hemorrhage, | . C. (1 | do. | |
| 23 | Callus, after fracture of the | e bones of th | | |
| | injected, | 11 1 | do. | |
| 23—1 | Tibia absorbed through by | y old ulcer, | | 1000 |
| - 0 0 | ligamentous union in it | | do. | 1826. |
| 232 | Osteo sarcoma of os femor | | | 1828. |
| 233 | Ligamentous union of frac | | | ••• |
| 24 | Callus, after fracture of the | | | |
| | injected | а, | do. | |
| 25 | Do. do. | | do. | |
| 26 | Caries in spine of infant, | | do. | |
| 27 | Do. adult, | | do. | |
| 27—1 | Do. do. | from the con | do. | |
| 27—2 | Do. do. | from the sar | | |
| 07 0 | Conviced wentchme freetung | dividual, | do. | 1000 |
| | Cervical vertebræ, fracture | e 01, | do. | 1826. |
| 27—4 | 2000 | | do. | 1830. |
| 27-5 | Ankle joint, caries of, | | do. | |

^{*} See Path. Anat., by W. E. Horner, p. 389.

ORGANS OF CIRCULATION.

| А. | | | |
|---------------|---|--------------|-------|
| 28 | Adult heart, H | orner. | |
| 28-1 | Do. | do. | 1830. |
| 282 | Do. minutely injected, | do. | 1832. |
| 29 | Fœtal do. | do. | |
| 30 | Do. do. showing foramen ovale, | do. | |
| 30-1 | Infant heart, with foramen ovale, open, | do. | 1830. |
| | Adult do. do. and vegetations | on | |
| | semilunar valves of aorta, case of Mrs. R | do. | 1830. |
| 31 | Heart of large shark, | do. | |
| 32 | Do. alligator, | do. | |
| 33 | Do. do. | do. | |
| 34 | Aneurism of abdominal aorta, by Dr. | A. | |
| | Tucker, | do. | |
| 35 | Laminated coagulated lymph, from 34, | do. | |
| 36 | Enlarged heart, | W. | |
| 36 — I | Hypertrophy of heart, found in Rev. Mr. (| C., H. | 1830. |
| 362 | Do. with dilatation, | do. | 66 |
| 37 | Adhesion of pericardium to heart, | W. | |
| 37—1 | Pericarditis of infant, presented by Dr. Hodg | ge, H. | |
| 372 | Do. adult, | do. | |
| 373 | Pericarditis with general adhesion, | do. | 1826. |
| 37—4 | Pericarditis found in Miss B., | do. | 1828. |
| 38 | Unnatural opening between the auricles | of | |
| | a child's heart, | do. | |
| 381 | Hypertrophy of ventricles of heart, | do. | |
| 382 | Aneurism of left ventricle of do. presen | t- | |
| | ed by Dr. Jackson, | do. | 1826. |
| 383 | Fungus hæmatodes of lymphatic glands | \mathbf{f} | |
| | the heart, by Dr. B. F. Bache, | do. | 66 |
| | Heart, lymphatic glands, scirrhus of, | do. | 66 |
| 385 | Hypertrophy of heart, Dr. Jackson, | do. | 1828. |
| 386 | Imperfect septum auriculorum, do. | do. | 66 |
| 39 | Aneurism of thoracic aorta, | do. | |
| 40 | Do. of arch of aorta, | do. | |
| 41 | A portion of 40, with trachea, | do. | |
| 42 | Commencing aneurism of the arch of aorta | , do. | |
| 42-1 | Aneurism of thoracic aorta, | do. | |
| 42-2 | Do. do. commencing, | do. | |
| 42-3 | Carbon, said to have been found in a popl | - | |
| | teal aneurism, presented by Dr. Jackson | | |
| | of Northumberland, | W. | |
| | | | |

| А. | | | |
|------|--|--------|-------|
| 42-4 | Incipient degenerescence of aorta, Ho | rner. | 1830. |
| 425 | Aneurism of aorta at arch, | do. | 66 |
| 426 | Do. do. from Dr. Worrell, | do. | 66 |
| 427 | Rupture of do.* | do. | 66 |
| 428 | Rupture of valve of aorta, | do. | 66 |
| 43 | Ossification of the valves of the aorta, | do. | |
| 44 | Do. do. | do. | |
| 441 | Ossified arteries, | do. | |
| | Do. do. | do. | |
| 443 | Aneurism of ascending aorta, | do. | 1826. |
| 444 | Aorta, minutely injected, | do. | 1832. |
| 445 | Vena cava, ascendens, do. | do. | 1832. |
| 45 | Polypus of a right auricle and ascending | | |
| | vena cava, deposited by Dr. Benjamin | n | |
| | Coates. [This preparation was resume | d | |
| | by Dr. Coates.] | do. | |
| 46 | Commencing aneurism of aorta, Phy | ysick. | |

ORGANS OF RESPIRATION.

| Cartilages of larynx, | Horner. | |
|--|---|--|
| Musculus levator glandulæ thyroideæ, | do. | |
| | , do. | 1827. |
| Lung section of infant, do. | do. | 66 |
| Do. do. | do. | " |
| Section of lung of adult, do. | do. | 1832. |
| Do. do. | do. | " |
| Larynx and trachea, do. | do. | 6.6 |
| Fætal lung, | do. | |
| Do. do. | do. | |
| Lung, adult, | do. | 1828. |
| Do. do. | do. | 1828. |
| Gills of rock fish, injected minutely, | do. | |
| Oyster, do. | do. | |
| Do. do. by Dr. Dorse | y, P. H. | |
| Lungs of a sea turtle, | W. | |
| Lungs and heart of alligator, | H. | 1828. |
| Small polypus from lining membrane of | tra- | |
| chea, producing suffocation and death | , af- | |
| ter symptoms of consumption, by Di | r. A. | |
| Tucker, | do. | |
| | Musculus levator glandulæ thyroideæ, Larynx and trachea, minutely injected Lung section of infant, do. Do. do. Section of lung of adult, do. Do. do. Larynx and trachea, do. Fætal lung, Do. do. Lung, adult, Do. do. Gills of rock fish, injected minutely, Oyster, do. Do. do. by Dr. Dorse Lungs and heart of alligator, Small polypus from lining membrane of chea, producing suffocation and death ter symptoms of consumption, by Dr. | Musculus levator glandulæ thyroideæ, Larynx and trachea, minutely injected, do. Lung section of infant, do. do. Do. do. do. Section of lung of adult, do. do. Do. do. do. Larynx and trachea, do. do. Fætal lung, do. Do. do. do. Lung, adult, do. do. Gills of rock fish, injected minutely, do. Do. do. do. Guls of rock fish, injected minutely, do. Do. do. by Dr. Dorsey, P. H. Lungs of a sea turtle, Lungs and heart of alligator, Small polypus from lining membrane of trachea, producing suffocation and death, after symptoms of consumption, by Dr. A. |

^{*} See page 125 of Path. Anat., by W. E. Horner, for history of case.

| Я. | | | |
|-------|--|------|-------|
| 54 | Larynx of individual who died from meat | | |
| | stopping in it while swallowing, by Dr. | | |
| | Meigs, Horn | ner. | |
| 54—1 | Ulcerated epiglottis, Captain B.,* | do. | 1830. |
| 54-2 | Trachea with membrane of croup, by Dr. | | |
| | Jackson, | do. | 66 |
| 543 | Do. do.† | do. | 66 |
| 55 | Membrane of croup, | do. | |
| 551 | Tubercular consumption of lung, | do. | |
| 552 | | do. | |
| 553 | Do. do. with pulmonary excavation, | do. | |
| 554 | | do. | |
| 555 | Tubercular consumption, with pulmonary | | |
| | excavation, | do. | |
| 556 | Coating of coagulating lymph on lung of in- | | |
| | fant formed during a peripneumony, | do. | |
| 557 | Collapsed lung from empyema, | do. | |
| 558 | Do. do. ‡ | do. | |
| 559 | Pleura in empyema, | do. | |
| 55-10 | | do. | |
| 55-11 | Encysted tumor, from under os hyoides,§ | do. | 1826. |
| 55-12 | Bronchial glands of infant enlarged, | do. | 66 |
| 55-13 | Lung, tubercular consumption of, | do. | 66 |
| 55-14 | Lung, apoplexy of, | do. | 182S. |
| 55-15 | | do. | 66 |
| 55-16 | Do. tubercle of, healed, | do. | 66 |
| 55-17 | Do. tubercles of, in an infantaged 3 months, | | |
| | (case book,) | do. | 66 |
| | Atrophy and collapse of lung from an adult, | do. | 1830. |
| | Chronic tubercles of lung, | do. | 66 |
| 55-20 | Hepatized lung from infant, | do. | 66 |
| 56 | Tendon of diaphragm, studded with spots of | | |
| | cartilage, (Osthexia,) | do. | |
| 57 | Pleura converted into cartilage (Osthexia,) | do. | |
| 57—1 | | do. | |
| | Pleura converted into cartilage, | do. | |
| 57—3 | Pleuritis pulmonalis of adult, | do. | 1830. |
| | | | |

^{*} See Path. Anat., by W. E. Horner, p. 302, for account of case. † 1d. p. 299. † Id. p. 230. § Extirpated by Dr. Physick.

ORGANS OF DIGESTION.

| 2 | | | |
|------------|---|-----|-------|
| Л. 58 | Teeth upon a board, Horn | nor | |
| | Teeth in pig's head, coloured by madder, | do. | 1826. |
| 58—2 | Teeth, two molar in pig, do. | do. | 66 |
| 58-3 | Teeth of pig, 5 months after being fed on | ao. | |
| - | madder, | do. | 66 |
| 58-4 | Alveoli softened in muriatic acid, | do. | 1828. |
| | Gubernacula of teeth in lower jaw, | do. | 66 |
| 58-6 | | do. | 66 |
| 59 | Teeth of lower maxilla, with their nerves, | do. | |
| | Exostosis of tooth, | do. | |
| 59-2 | Teeth, irregular growth of fangs, | do. | 1826. |
| 60 | Infantile lower maxilla, injected minutely, | | |
| | to show capsules of the teeth, | do. | |
| 60—1 | Teeth in infant lower jaw, pulps and cap- | | |
| | sules finely injected, | do. | 1828. |
| | Dentition in infant, upper jaw finely injected, | do. | 66 |
| 61 | Infantile lower maxilla, injected to show | , | |
| | capsules of the teeth, | do. | |
| 62 | Do. do. | do. | |
| 63 | Do. upper maxilla, do. | do. | |
| 64 | Side view of mouth and throat, minutely | do. | |
| 65 | injected, Do. do. do. | do. | |
| | Parotid gland, injected with mercury, | do. | 1832. |
| 65—2 | Do. do. | do. | 66 |
| 66 | Tongue with nerves dissected, | do. | |
| | Do. minutely injected, | do. | 1832. |
| 66-2 | | do. | 66 |
| 67 | Tongue of a monkey, | do. | |
| 67—1 | | do. | |
| 68 | Stomach and spleen minutely injected, | do. | |
| 69 | Stomach of an adult, | do. | |
| 70 | Do. minutely injected, | do. | |
| 71 | Section of stomach, do. | do. | |
| 72 | Do. do. do. | do. | |
| 73 | Pyloric orifice, do. | do. | |
| 74 | Do. dissected, | do. | |
| 7 5 | Coats of the stomach, | do. | |
| 76 | Do. do. | do. | |
| 77 | Fætal stomach, injected, | do. | |
| | C | | |

| А. | | | ` | |
|-------|---|------|------------|-------|
| 77-1 | Stomach, infant, section of, minutely | inie | cted. | |
| | , | mje | Horner. | |
| 78 | Section of small intestines, | do. | do. | |
| 79 | | do. | do. | |
| 80 | 70 | lo. | do. | |
| 81 | Do. do. d | lo. | do. | |
| 811 | Small intestine, infant, section of, i | inje | cted, do. | 1827. |
| 812 | | lo. | do. | 66 |
| 82 | Mucous glands of small intestines, | | do. | |
| 83 | Section of small intestines, injected r | nint | itely, do. | |
| 84 | Do. do. d | | Physick. | |
| 841 | Jejunum, sections of, | | Horner. | 1827. |
| 842 | Ileum, section of, | | do. | 66 |
| 843 | Lacteals of ileum, filled with chyle, | * | do. | 1828. |
| 84—4 | Villi of jejunum filled with chyle,† | | do. | 66 |
| 85 | Nerves of small intestines, | | do. | |
| 86 | Section of colon injected, | | do. | |
| | Colon, sigmoid flexure of, inverted, | , | do. | 1827. |
| 87 | Section of colon injected, | | do. | |
| 87—1 | Colon, infant, section of, minutely | inje | cted, do. | 1827. |
| 87—2 | | | do. | 66 |
| 88 | Head of colon injected, | | do. | |
| 89 | Do. do. do. | | do. | |
| 90 | Do. do. | | do. | |
| 91 | Rectum, | | do. | |
| 91—1 | | | do. | |
| 92 | Stomach of a calf, | | do. | |
| 92-1 | Stomach of an alligator, | | do. | 1828. |
| 93 | Tumor of æsophagus, | | P. H. | |
| 931 | Cancer of tongue in old woman, | | Horner. | |
| | Esophagus, tumor of,‡ | | _ do. | 182S. |
| 94 | Esophagus with a copper in it,§ | | Dorsey. | |
| 941 | Fibrous tumor of palate, producing d | | | |
| 0.5 | taken from Mr. D., | | Horner. | 1830. |
| 95 | Cancer of stomach, Miss B., | | do. | |
| 952 | Scirrhus of stomach, Mr. D., | | do. | |
| 953 | 70 | | do. | |
| | 401 | C | do. | 1826. |
| 95_ 5 | Stomach, ulceration of mucous coat of | 01, | do. | 66 |
| 303 | Mucous coat of stomach, inflamed, (oplate,) | on g | | |
| | prace, j | | do. | 1828. |

^{*} See Path. Anat., p. 122, for case. † Ibid. ‡ Ibid. p. 197, for case. § See Dorsey's Surgery, for case. § See Path. Anat., p. 200, for case.

| А. | | | |
|--------|---|------|-------|
| | Stomach, all the coats inflamed, (on glass | | |
| | plate,) Hor | ner. | 1828. |
| 957 | Do. do. in a glass jar, | do. | 66 |
| 958 | Do. cellular coat of, inflamed, (on glass | | |
| | plate,) | do. | 66 |
| 959 | Stomach, scirrhus of, in adult, | do. | 66 |
| 95-10 | Do. chronic inflammation of, | do. | 66 |
| 95-11 | Do. infant, Mollescence of, (by Dr. | | |
| | Hays,) | do. | 66 |
| 95-12 | Chronic inflammation of stomach, | do. | 1830. |
| 96 | Coagulum of milk formed in stomach, | do. | |
| 97 | Stomach of yellow fever patient of 1820, | do. | |
| 98 | Black vomit of do. | do. | |
| 99 | Ulceration of mucous coat of small intestine, | do. | |
| 100 | Do. do. injected, | do. | |
| 1001 | Chronic peritonitis of small intestine, | do. | 1828. |
| 100-2 | Do. do. same case, | do. | 66 |
| 101 | Intussusceptio intestinorum in a child,* | do. | |
| 101—1 | Enlarged mesenteric glands in infant,† | do. | 1826. |
| 101-2 | Intestinum ileum inflamed, (on glass plate,) | do. | 1828. |
| 1013 | Do. do. in a bottle, | do. | 66 |
| 101-4 | Mesenteric gland, carcinoma of, from same | | |
| | patient as 142–2 | do. | 66 |
| 102 | Colon, having a fistula between it and the | | |
| | thigh, from abscess in right iliac region,‡ | | |
| 102-1 | Inflamed colon, | do. | 1826. |
| 102-2 | | | |
| 1023 | | | 1828. |
| 102-4 | Colon, chronic inflammation of, | do. | 66 |
| 102—5 | Do. do. same subject, | | 66 |
| 1026 | Do. ulceration of, | do. | 66 |
| 102—7 | Do. follicular inflammation of, | do. | 66 |
| 102-8 | | do. | •• |
| 1029 | Small intestine, inflammation of, same case | 1. | 66 |
| | as 102–8, | do. | |
| 102-10 | Follicular inflammation of colon in a child, | | 1830. |
| 102-11 | Colon from patient, dead from dysentery, | do. | |
| 102-12 | Colon of patient dead from cholica picto- | .1 - | 66 |
| | num,** | do. | |
| 103 | Stricture of rectum, | do. | 1996 |
| 103—1 | Prolapsus of rectum, Dr. Harlan, | do. | 1826. |
| | * See Path. Anat., p. 207, for case. | | |

^{*} See Path. Anat., p. † Id. p. 155, for case. † Id. p. 217, for case. § Id. p. 176, for case. ¶ Id. p. 178, for case. ¶ Id. p. 180, for case. * Id. p. 203.

| Q | | | |
|---------------|--|------------|-------|
| A. | Cancer of rectum, (case book Mrs. M.,) | Horner. | 1828. |
| 103-2 | Scirrhus of rectum, | do. | 1830. |
| 103-3 | Fibrino-mucous substance, discharged | | , |
| 105-1 | anum, from a gentleman, Mr. M., ha | | |
| | the piles badly, | do. | 66 |
| 104 | | P. H. | |
| | Tape worm, Do. | do. | |
| 105 106 | | | |
| 100 | Section of child's liver, injected minu | Horner. | |
| 705 | D- do | do. | |
| 107 | Do. do. | | |
| 107-1 | Liver, section of, in infant, minutel | | 1826. |
| 107 0 | jected | do. | 1620. |
| 107-2 | Do. do. | do. | |
| 107—3 | Do. do. | do. | 1827. |
| | Gall bladder, | do. | 1830. |
| | Bile from gall bladder, | do. | ••• |
| 108 | Lymphatics of liver, | Physick. | |
| 109 | Section of scirrhous liver, | Horner. | |
| 110 | Do. do. | do. | |
| 111 | Do. do. | do. | |
| | Liver, commencing scirrhus of, | do. | |
| | Liver, very small, from adult epileptic fe | male, do. | 1827. |
| 111 —3 | Lobulus spigelii, very large, | do. | 66 |
| 111-4 | Liver, abscess of, | do. | 66 |
| 111-5 | Liver, fungus hæmatodes of, | do. | 66 |
| 111-6 | Liver, 111-5, section of, | do. | 66 |
| 111-7 | Liver, abscess of, | do. | 1828. |
| 111-8 | Scirrhus liver, (Capt. B.,)* | do. | 1830. |
| 111-9 | Cancer of liver, | do. | 66 |
| 112 | Section of spleen, injected minutely, | do. | |
| 113 | Do. do. | do. | |
| 1131 | Spleen of infant, injected, | do. | 1827. |
| 113-2 | Spleen, infant, section of, minutely inje | ected, do. | 66 |
| 1133 | | do. | 66 |
| 114 | Spleen, having the pulp washed out, | do. | |
| 115 | Spleen of calf, | do. | |
| 116 | Spleen ossified on surface, (osthexia) | do. | |
| | Spleen, very large, | do. | 1827. |
| 116-2 | | do. | 1828. |
| | Spleen, tubercles of, same patient as 1 | 16-2. do | " |
| 116-4 | Spleen, apoplexy of, | do. | 66 |
| 1165 | Do. do. same patient, | do. | 66 |
| 116-6 | Do. ossification of fibrous coat, | do. | 66 |
| | Pancreas of infant, minutely injected, | do. | 66 |
| 116-8 | Bone taken from the spleen, | do. | 1830. |
| | - one spreen, | ио. | 1000. |

^{*} See Path. Anat., p. 302, for case,

EMUNCTORIES.

| А. | | | |
|-------|--------------------------------------|---------------|-------|
| 117 | Kidney, injected minutely, | Horner. | |
| 118 | Do. do. | do. | |
| 119 | Section of kidney, do. | do. | |
| 120 | Do. do. do. | do. | |
| 121 | Do. do. do. | do. | |
| 122 | Do. do. do. | do. | |
| 123 | Do. do. do. | do. | |
| 123—1 | Kidney, infant, section of, minutely | injected, do. | 1827. |
| 123-2 | | do. do. | 66 |
| 123—3 | Do. do. | do. do. | 66 |
| 123-4 | Kidneys, natural coalition of acro | ss spine, | |
| | presented by Dr. F. Horner, | do. | 1828. |
| 123—5 | Natural coalition of kidneys, | do. | 1830. |
| 124 | Kidney suppurated from calculus, | do. | |
| 125 | Do. do. | Р. Н. | |
| 126 | Do. do. | do. | |
| 126—1 | Marasmus of kidney, | Horner. | |
| 126-2 | Kidney, fungus hæmatodes of, | do. | 1826. |
| 126-3 | Kidney, diabetic, | do. | 66 |
| 126-4 | Kidney, marasmus of, presented | by Dr. | |
| | Beesley, | do. | 1828. |
| 126-5 | Kidneys, chronic inflammation of, | in an in- | |
| | fant, presented by Dr. Hodge, | do. | 66 |
| 126-6 | Section of urinary bladder, minutely | injected, do. | 66 |
| | | | |

MALE ORGANS OF GENERATION.

| А. | | | |
|-------|-------------------------------------|---------------|-------|
| 127 | Side view of penis and bladder, | Horner. | |
| 128 | Do. do. | do. | |
| 129 | Do. do. | do. | |
| 130 | Penis, urethra cut open, | do. | |
| 130-1 | Corpus cavernosum and spongiosum | of penis, do. | |
| 130-2 | Penis of infant, minutely injected, | do. | 1832. |
| 131 | Testicle, quicksilver injection of, | Wistar. | |
| 131-1 | Tubulus seminiferus, injected and | unravel- | |
| | led, by Dr. R. L. Fearn, | Horner. | 1830. |
| 132 | Testicle, quicksilver injection of, | Physick. | |
| 132—1 | Tubuli seminiferi unravelled, | Horner. | 1826. |
| | | | |

| 0 | | | |
|-------------|---|------|-------|
| Я. 139—2 | Tubuli with corpus highmorianum, Horn | er. | 1826. |
| 132-3 | Tubuli seminiferi, injected by Dr. Fearn, | do. | 1828. |
| 132-4 | Do. do. by Dr. Hopkinson, | do. | 66 |
| 132-5 | | do. | 66 |
| 132—6 | i dodii ociiiiiici i | do. | 66 |
| 132—7 | | do. | 1830. |
| | | do. | 66 |
| 132—9 | | | |
| 102 — 3 | Togno, | do. | 66 |
| 132-10 | Testicle injected with quicksilver, by Dr. | | |
| | Hopkinson, | | 1832. |
| 133 | Lymphatics of spermatic cord of a horse, Wish | ar. | |
| 134 | Tunica vaginalis testis, Horn | - | |
| 135 | D 0. | do. | |
| 136 | 1 Tostate grand emar 500, | do. | |
| 137 | Do. | do. | |
| 138 | Do. till a lose child god, | do. | |
| 139 | D 0. | H. | |
| 139—1 | Prostate gland enlarged, with hypertropion | | |
| | of urinary bladder, Horn | ier. | |
| 139—2 | Prostate gland enlarged, with the lower fun- | | |
| | dus of the bladder having a sac or pouch | J., | |
| | in it, | do. | |
| 139—3 | Prostate gland enlarged, | do. | |
| 139-4 | Do with cartilaginous tubercle on it, | uo. | |
| 139—5 | False passages in urethra with bladder in- flamed, | do. | |
| 139—6 | Enlarged prostate, patient aged 83, operated | | |
| 100-0 | on for stone by Dr. Horner, June 1825, | | |
| | died on 10th day afterwards, incision in | | |
| | prostate not healed, | do. | 1826. |
| 1397 | Sloughing of urethra and abscess under its | | |
| 100 . | membranous part, communicating with | | |
| | rectum, | do. | 66 |
| 1398 | Membrane of urethra enlarged from stricture, | do. | 66 |
| | Prostate gland, cancer of, | do. | 66 |
| | Perineum, fistula of, and of thigh, | do. | 1827. |
| 139-11 | Bladder, male, chronic inflammation of, and | | |
| | of surrounding cellular substance, | do. | 1828. |
| 139-12 | Urinary bladder with calculus in,* | do. | 6.6 |
| | Scrotum, chronic inflammation of, | do. | 6.6 |
| 139-14 | Cyst behind prostate discharging into ure- | | |
| | thra, | do. | 1827. |
| 139-15 | Bladder of a patient who died at Pennsyl- | | |
| | vania Hospital, from lateral operation, | do. | 1830. |
| | * See Path. Anat., p. 193, for case. | | |
| | 200 x 1111. 1211.111, pr. 120, 101 01100. | | |

| А. | | • | | |
|--------|-----------------------|------------------|---------|-------|
| 139-16 | Stricture of urethra, | with calculus of | blad- | |
| | der, Mr. D., | | Horner. | 1830. |
| 140 | Scirrhus of scrotum, | | do. | |
| 141 | Do. testicle, | | do. | |
| 142 | Do. do. | | do. | |
| 142—1 | Testicle, carcinomato | us, extirpated b | y Dr. | |
| | Horner, | | do. | 1826. |
| 142-2 | Do. do. | extirpated b | y Dr. | |
| | Randolph,* | · | do. | 1828. |
| 142-3 | Do. carcinoma c | f, P. H. | do. | |

FEMALE ORGANS OF GENERATION.

| А. | | | |
|-------|---|----------|--------|
| 143 | Female organs of generation with hyme | пРН | |
| 144 | | Horner. | |
| 145 | Do. do. | do. | |
| 146 | Do. do. | do. | |
| | Uterus injected, | do. | |
| | Uterus, virgin, | do. | 1826. |
| 147-2 | Ovarium, virgin, vesicles of, | do. | 66 |
| 147—3 | | do. | 66 |
| | Vulva of a black infant, | do. | 1828. |
| | Viscera of pelvis in female infant, minu | | 10207 |
| 11, | injected, | do. | 66 |
| 1476 | Ovarium with corpus luteum, | do. | 66 |
| 148 | | Wistar. | |
| 149 | | Horner. | |
| | Placenta of cat injected with quicksil | | |
| 1451 | by Dr. T. F. Betton, | ,,,, | 1832. |
| 150 | Labia interna enlarged, | Р. Н. | -00,00 |
| | | Horner. | |
| | Uterus with small scirrhosities, presente | | |
| | Dr. Ritchie, | do. | |
| 151-2 | Occlusion of vagina from inflammation. | do. | 1826. |
| 151-3 | Uterus, large scirrhus of, (Dr. Ash,) | do. | 66 |
| 151-4 | Uterus, large scirrhus of, | do. | 66 |
| | | | |
| 1515 | | | |
| 1515 | Bladder distended and perineum lacer in a female, | | 66 |
| | Bladder distended and perineum lacer in a female, | ated do. | 66 |
| | Bladder distended and perineum lacer | ated do. | 1830. |

^{*} See Path. Anat., p. 191, for case.

| А. | | | |
|-------|--|-------|-------|
| 152 | Scirrhus of the uterus, Ho | rner. | |
| 153 | Do. do. | do. | |
| 154 | Do. do. very large, | do. | |
| | Uterus, large scirrhus, presented by Dr | | |
| | Betton, | do. | |
| 155 | Cancer of the uterus, | do. | |
| 156 | Do. do. | do. | |
| 157 | Do. do. | do. | |
| 1571 | Uteri cervix, cancer of, | do. | |
| 158 | Procidentia uteri, | do. | |
| 159 | Hydatids of the uterus, | do. | |
| | Do. do. | do. | 1830. |
| 160 | Ovarium, dropsical, | do. | |
| | Ovarium, very large, dropsy of, presente | d | |
| | by Dr. Meigs, | do. | |
| 160-2 | Cellular ovarium, dropsy of, | do. | |
| | Ovarium, scirrhus of, Dr. O. Taylor,* | do. | |
| | Ovarium, very large, dropsy of, | do. | 1827. |
| | Ovaria with adhesion of fallopian tubes, | do. | 66 |
| | Ovaria, dropsy of on both sides, Dr. Wharton | | 1828. |

CONCEPTION AND PREGNANCY.

| А. | | | |
|-------|---|------|-------|
| 161 | Uterus two days after delivery, Hor | ner. | |
| 161-1 | Uterus with placenta adhering, patient died | | |
| | from hæmorrhage, | do. | |
| 1612 | Uterus two days after delivery, having pha- | | |
| | gædenic ulcer of neck communicating with | | |
| | bladder, presented by Dr. Sharpless, | do. | |
| 161-3 | Uterus five days after delivery, death from | | |
| | puerperal fever, Mrs. R., | do. | 1830. |
| 1614 | Uterus one month after natural delivery, | do. | 66 |
| | Follicles muciparous at cervix in impreg- | | |
| | nated uterus, Mrs. R., | do. | 6.6 |
| 162 | Uterus two days after delivery, | do. | |
| 163 | Placenta adhering to uterus, the latter was | | |
| | ruptured and the patient died, | do. | |
| 164 | Placenta injected minutely, | do. | |
| 164-1 | Placenta macerated, | do. | |
| | Placenta with three cords, (Dr. Meigs,) | do. | 1830. |
| 202 | 1 1400 (D1. 1/101809) | | 10001 |

^{*} See Path. Anat., p. 213, for case.

| A. | • | | |
|-------|--|-------|-------|
| 165 | Cotyledons of cow's uterus, Hor | rner. | |
| 166 | Do. do. | do. | |
| 167 | Section of gravid uterus in cow, | do. | |
| 168 | Do. do. | do. | |
| 169 | Do. do. | do. | |
| 170 | Do. do. | do. | |
| 171 | Do. do. | do. | |
| 172 | Do. do. | do. | |
| 173 | Do. do. | do. | |
| 174 | Do. do. | do. | |
| 175 | Human abortion of about five weeks, show- | | |
| | ing the decidua vera, reflexa, and ovum, | do. | |
| 176 | Decidua vera of five weeks, | do. | |
| 177 | Decidua reflexa, with chorion of four weeks. | | |
| 178 | Decidua reflexa, with chorion and amnion | | |
| 0 | of six weeks, | do. | |
| 179 | Ovum of six weeks, | do. | |
| 180 | Embryo of five weeks, | do. | |
| 181 | Do. of six do. | do. | |
| 182 | Do. of seven do. | do. | |
| 183 | Do. of eight do. | do. | |
| | Fœtus of eight or nine weeks, | do. | 1826. |
| | Embryo with vesicula umbilicalis, | do. | 1827. |
| | Fœtus of eight weeks, showing brain and spi- | | 1021. |
| 1000 | nal marrow, | do. | 1828. |
| 183-4 | | do. | " |
| 184 | Embryo of nine weeks, | do. | |
| 185 | Do. ten do. | do. | |
| 186 | Do. eleven do. | do. | |
| 187 | Do. twelve do. | do. | |
| 188 | Do. three months, | do. | |
| 189 | Fœtus of three and a half months, | do. | |
| 190 | Do. three and three-quarters do. | do. | |
| 191 | Do. do. do. do. | do. | |
| 192 | Do. four months, | do. | |
| 193 | Do. four and a half do. | do. | |
| 194 | Do. five months, | do. | |
| 195 | Do. do. | do. | |
| 196 | Do. do. | do. | |
| 197 | Do. five and a half do. | do. | |
| 198 | Do. do. do. | do. | |
| 199 | Do. five months, within its membranes, | | |
| 1991 | Triplets of nine months, | do. | |
| | Impregnated uterus of five months, Mrs. R. | | 1830. |
| 199-3 | Do. do. seven do. Mrs. D., | | 44 |
| 100-0 | 200 | | |

[•] From same patient as 234-2.

| А. | | |
|---|--|------------|
| 200 | Thoracic and abdominal viscera of a fætus of | |
| ~00 | five and a half months, Horne | 0. F |
| 201 | 70 | |
| 202 | , | <i>u</i> |
| | - | er. lo. |
| 203 | | |
| 204 | | ło. |
| 205 | , | lo. |
| 205—1 | | |
| | death till putrefaction, presented by Dr. | , |
| | — · · · · · · · · · · · · · · · · · · · | do. |
| 205—2 | Fœtus discharged through the rectum, (Dr. | |
| | | lo. 1826. |
| 206 | Ovarium with a tooth on the side, having | |
| | been in an encysted state, and contained | |
| | , | lo. |
| 207 | Hair belonging to 206, | do. |
| 208 | Ovarium with bicuspis tooth growing on it, of | lo. |
| 209 | Fœtus without brain, | do. |
| 2091 | Cranium of an anencephalous fœtus, | ło. |
| | Fifth metatarsal bone of negro, with two | |
| | | lo. |
| 2093 | Fœtus with hair-lip, umbilical hernia, and | |
| | | do. 1826. |
| 2094 | | do. " |
| | Double fœtus, from Dr. Hayward of N. C., | |
| | Fœtus with intestines in thorax, Dr. Harlan, | |
| 2097 | | |
| ,,,,,,,,,,,,,,,,,,,,,,,,,,,,,,,,,,,,,,, | nation to trunk instead of lower extremi- | |
| | ties, passed among the populace for a mer- | |
| | | do. 1827. |
| 2098 | | lo. " |
| | | lo. 1830. |
| | Bicephalous fœtus, no brain or spinal marrow, o | |
| 209_11 | | |
| 200-11 | 3.6 | 10. |
| 209-13 | T) 11 C. | lo. 1830. |
| 209-14 | | 10. |
| 210 | | 10. |
| | The state of the s | lo. |
| 211 | The state of the s | lo. |
| 212 | | lo. |
| 213 | 7 | lo. |
| 214 | 70 | lo. |
| 215 | TO 1 | lo. |
| 216 | The state of the s | lo. |
| 217 | | lo. |
| 218 | Do. do. | lo. |
| | | |

| $\mathcal{A}.$ | | | | | |
|----------------|---------------|----------|----------------|----------|--------|
| 219 | Germination i | n Indian | corn, | H | orner. |
| 220 | Do. | do. | , | | do. |
| 221 | Do. | do. | | | do. |
| 222 | Embryo from | incubate | d egg of pu | ıllus ga | al- |
| | ~ | linace | us, five days | S, | do. |
| 223 | Do. | do. | six days, | | do. |
| 224 | Do. | do. | · · · | do. | do. |
| 225 | Do. | do. | ten | do. | do. |
| 226 | Do. | do. | eleven | do. | do. |
| 227 | Do. | do. | twelve | do. | do. |
| 228 | Do. | do. | thirteen | do. | do. |
| 229 | Do. | do. | fourteen | do. | do. |
| 230 | Do. | do. | sixteen | do. | do. |
| 231 | Do. | do. | eighteen | do. | do. |
| 232 | Do. | do. | twenty | | do. |
| 233 | Spawn of leec | hes, | Ť | | do. |
| 234 | Fungus forme | | ed pot of size | e, colou | r- |
| | | | hout putrefa | | do. |

ORGANS OF SENSATION.

ENCEPHALON, SPINAL MARROW, NERVES.

| А. | | | |
|--------|--|------|-------|
| 234-1 | Cerebrum, section of, injected minutely, Hor | ner. | 1827. |
| 2342 | | do. | 66 |
| 234-3 | Cerebellum, do. | do. | 66 |
| 2344 | Spinal marrow of adult, | do. | 66 |
| 2345 | Do. of infant, injected, | do. | 66 |
| | Sciatic nerve, infant do. | do. | 66 |
| | Do. adult, spread out, | do. | 1828. |
| | Do. do. | do. | 66 |
| 2349 | Medulla spinalis of adult, | do. | 66 |
| 234-10 | Do. do. | do. | 66 |
| 234-11 | Do. membrane of, | do. | 66 |
| 234-12 | Arachnoid membrane of medulla spinalis os- | | |
| | sified, by Dr. Lawrence, | do. | 1824. |
| 234-13 | Arachnitis of medulla spinalis,* | do. | |
| 234-14 | Tubercle in pons varolii,† | do. | |
| 234-15 | Tubercle of right thalamus nerv. optic,‡ | do. | |
| 234-16 | Tubercle of hemisphere,§ | do. | |
| | | | |

^{*} See Path. Anat., p. 419, for case.

[†] Id. p. 367. ‡ Id. p. 367. § Id. p. 369.

| А. | | | |
|--------|---|-------|-------|
| 234-17 | Ramollissement of cerebrum,* Hor | rner. | |
| 234-18 | Do. do. same subject, do. | do. | |
| 234-19 | Hydatid from ventricle of brain, | do. | |
| 234-20 | Ossification in plexus choroides, | do. | |
| 234-21 | Do. in dura mater, | do. | |
| 234-22 | Tubercle on crus of cerebellum,† | do. | 1830. |
| 234-23 | Apoplexy of, (see case book, | | 66 |
| 234-24 | Hydrocephalus extracephalic of infant,‡ | do. | 66 |
| 234-25 | Periphery of lateral ventricles stripped of | | |
| | in hydrocephalus chronicus, § | do. | 66 |
| 234-26 | Chronic inflammation of dura mater, | do. | 66 |
| 234-27 | Acute do. do. | do. | 66 |
| | Spinal marrow of infant, minutely injected | | 1832. |

EYE.

| 235 | Eyelids of fœtus, injected minutely, | Horner. | |
|-------|--------------------------------------|---------|-------|
| 235—1 | Eyelids injected minutely, | do. | 1827. |
| 235-2 | Ďo. do. | do. | 66 |
| 236 | Eyelids of fœtus, injected minutely, | do. | |
| 237 | Do. do. | do. | |
| 238 | Tunica sclerotica, | do. | |
| 239 | Do. do. | do. | |
| 240 | Do. choroides, | do. | |
| 241 | Do. do. | do. | |
| 242 | Do. do. | do. | |
| 243 | Do. do. injected minutely, | do. | |
| 244 | Do. do. | do. | |
| 245 | Do. of fœtus, do. | do. | |
| 245—1 | Choroidea, | do. | 1827. |
| 245-2 | Do. | do. | 66 |
| 245-3 | Do. of adult, | do. | 1830. |
| 245-4 | Do. of infant, minutely injected, | do. | 1832. |
| 2455 | Do. do. | do. | " |
| 246 | Iris of fœtus, do. | do. | |
| 247 | Ciliary processes injected, | do. | |
| 248 | Iris, | do. | |
| 249 | Do. | do. | |
| 250 | Tunica retina, | do. | |
| 251 | Do. do. | do. | |
| 252 | Do. do. | do. | |
| | | uo. | |

^{*} See Path. Anat., p. 426, for case. † Id. p. 443—also, preparation 199-3. † Id. p. 448. § Id. p. 437.

| А. | | | | |
|------|---------------------------------|---------------|----------|-------|
| 253 | Vertical section of the eye, | to show co | pats | |
| | and | humours, I | iorner. | |
| 254 | Do. do. | | do. | |
| 255 | Do. do. | | do. | |
| 256 | Do. do. | | do. | |
| 257 | Do. do. | | do. | |
| 258 | Do. do | | do. | |
| 259 | Lens, | | do. | |
| 260 | Do. | | do. | 1000 |
| 260- | 1 Lens and tunica hyaloidea, | | do. | 1830. |
| 261 | Choroides of sheep, | | do. | |
| 262 | Do. do. | | do. | |
| 263 | Ciliary processes of sheep, | | do. | |
| 264 | Do. do. | | do. | |
| 265 | Lens and iris of sheep, | | do. | 1000 |
| 265- | -1 Sclerotica of a seal, (phoca | vitulina,) | do. | 1830. |
| 265- | -2 Iris of do. | | do. | 66 |
| 265- | _3 Tunica hyaloidea do. | | do. | 66 |
| 265- | _4 Eye of a devil fish, (Raya) | | do. | 66 |
| 265- | _5 Sclerotica do. | | do. | ••• |
| 266 | Tunica hvaloidea of bullock | | Physick. | |
| 267 | Do. do. do. v | ertical secti | | |
| 267- | -1 Carcinoma of eyeball, | | Horner. | |
| | ~ | | | |

EAR.

(For the most part in bell glasses.)

| | <u> </u> | | |
|-------|--|----------|-------|
| 268 | Six views of tympanum, | Horner. | |
| 269 | Ten do. | do. | |
| | Eight do. and labyrinth | i, do. | |
| 270 | Eight views of labyrinth, | do. | |
| 271 | Two labyrinths, (and five casts of do. | W.) do. | |
| 272 | Two labyrinths, (and live casts of do. | P. H. | |
| 273 | Cast of labyrinth, | | |
| 273-1 | A board holding several casts of the | laby- | 1001 |
| | rinth, by Dr. Goddard, | | 1831. |
| 274 | Cast of bones of tympanum, in brass, | P. H. | |
| 275 | Cavity of tympanum, injected, | Horner. | |
| 275 1 | Tympanum, minutely injected, | do. | 1828. |
| | T-kinth injected | do. | |
| 276 | Labyrinth injected, | Physick. | 1790. |
| 277 | Petrous bone, injected, | Horner. | 1,000 |
| 278 | Membrana tympani, do. | | 1000 |
| 9781 | Membrana tympani, minutely injecte | d, do. | 1828. |

NOSE.

Schneiderian membrane on septum, injected, H. 279—1 Snout of a black bear, do.

| 284 Hand | I, injected minutely, | Horner. | |
|-------------|-------------------------------|---------|-------|
| 284—1 Do. | | do. | 1832. |
| 285 Finge | er, do. | do. | |
| 286 Cutis | vera of fœtal head, do. | do. | |
| 287 Do. | do. | do. | |
| 288 Finge | er, injected minutely, | do. | |
| 289 Do. | do. | do. | |
| 290 Child | l's arm, do. | do. | |
| 291 Child | | do. | |
| 291-1 Skin, | | do. | 1827. |
| 291—2 Do. | do. | do. | 66 |
| 292 Rete: | mucosum of finger injected, | do. | |
| 293 Do. | do. do. | do. | |
| 293-1 Rete | mucosum of an African, | do. | 1827. |
| 293—2 Do. | do. | do. | 66 |
| 293-3 Layer | rs of skin in do. | do. | 1830. |
| | mucosum of finger injected, | do. | |
| | le of sole of the foot, | do. | |
| | vera, marked with Indian in | nk, do. | |
| | nails of a female aged 90, | | |
| gro | owth, Dr. Meigs,) | do. | 1826. |
| | callous tumor of, | do. | 1827. |
| 294—5 Toe n | nail, hypertrophy of, | do. | 1830. |
| | rption of colouring matter of | | |
| | um of mons veneris of Africa | | |
| | of leprosy in a negro, from | | |
| ing. | | | |
| - O | | | |

MISCELLANEOUS ARTICLES IN MORBID ANATOMY.

| А. | | |
|-----|------------------|---------|
| 297 | Inguinal hernia, | Horner. |
| 298 | Do. do. | do. |

| А. | | | |
|---|--|------------------------------------|-------|
| | | | |
| 299 | 0 | rner. | |
| 300 | Ventro inguinal hernia, | do. | |
| 301 | Sac of do. do. | do. | |
| 301—1 | Inguinal hernia, patient operated on by Dr. | | |
| | Horner,* | do. | 1826. |
| 301—2 | Hernia, umbilical, large strangulated, | do. | 1827- |
| 302 | See 234–12,† | | |
| 3021 | See 234–13,† | | |
| 303 | See 234–19,† | | |
| 303—1 | See 234–20,† | | |
| 303-2 | See 234–21,† | | |
| | Dura mater, tumor of, taken from a maniacal | | |
| | patient in the Pennsylvania Hospital, de- | | |
| | posited by Dr. Coates, and subsequently | | |
| | taken away by do., | do. | |
| 303-4 | Abscess of brain,‡ | do. | 1826. |
| | See 234–14,† | | |
| | Sec 234–15,† | | |
| | See 234–16,† | | |
| | See 234–17,† | | |
| | See 234–18,† | | |
| 304 | Tumor cut from the side of the face of a man, | | |
| | | Н. | |
| 305 | See 142–3,† | | |
| 306 | | | |
| | Fungus næmatodes of thigh, for | ner. | |
| 307 | 0 / | ner. . H. | |
| | Carcinoma of eye, P | | |
| 307—1 | Carcinoma of eye, See 267-1,† | . H. | |
| 307—1 | Carcinoma of eye, See 267-1,† Carcinoma of orbit, extirpated by Dr. Gib- | . H. | 1828. |
| 307—1 307—2 | Carcinoma of eye, See 267-1,† Carcinoma of orbit, extirpated by Dr. Gibson, December 19, 1827, from boy,§ Hor | ner. | 1828. |
| 307—1 307—2 | Carcinoma of eye, See 267-1,† Carcinoma of orbit, extirpated by Dr. Gibson, December 19, 1827, from boy,§ Hor Carcinoma of antrum highmorianum, same | ner. | 1828. |
| 307—1 307—2 307—3 | Carcinoma of eye, See 267-1,† Carcinoma of orbit, extirpated by Dr. Gibson, December 19, 1827, from boy,§ Hor Carcinoma of antrum highmorianum, same case, | . H. | |
| 307—1 307—2 307—3 308 | Carcinoma of eye, See 267-1,† Carcinoma of orbit, extirpated by Dr. Gibson, December 19, 1827, from boy,§ Hor Carcinoma of antrum highmorianum, same case, Scirrhus tumor, P | ner. | |
| 307—1 307—2 307—3 308 309 | Carcinoma of eye, See 267-1,† Carcinoma of orbit, extirpated by Dr. Gibson, December 19, 1827, from boy,§ Hor Carcinoma of antrum highmorianum, same case, Scirrhus tumor, Poirrhus of female breast, | do. | |
| 307—1 307—2 307—3 308 309 309—1 | Carcinoma of eye, See 267-1,† Carcinoma of orbit, extirpated by Dr. Gibson, December 19, 1827, from boy,§ Hor Carcinoma of antrum highmorianum, same case, Scirrhus tumor, Scirrhus of female breast, Scirrhus of do. | do. do. | 66 |
| 307—1 307—2 307—3 308 309 309—1 309—2 | Carcinoma of eye, See 267-1,† Carcinoma of orbit, extirpated by Dr. Gibson, December 19, 1827, from boy,§ Hor Carcinoma of antrum highmorianum, same case, Scirrhus tumor, Scirrhus of female breast, Scirrhus of do. Do. Do. | do. do. do. do. do. | 1826. |
| 307—1 307—2 307—3 308 309 309—1 309—2 310 | Carcinoma of eye, See 267-1,† Carcinoma of orbit, extirpated by Dr. Gibson, December 19, 1827, from boy,§ Hor Carcinoma of antrum highmorianum, same case, Scirrhus tumor, Scirrhus of female breast, Scirrhus of do. Do. do. Fibrous tumor, P. | do. do. do. do. do. do. | 1826. |
| 307—1 307—2 307—3 308 309 309—1 309—2 310 311 | Carcinoma of eye, See 267-1,† Carcinoma of orbit, extirpated by Dr. Gibson, December 19, 1827, from boy,§ Hor Carcinoma of antrum highmorianum, same case, Scirrhus tumor, Scirrhus of female breast, Scirrhus of do. Do. do. Fibrous tumor, Do. do. from thigh, Hor | do H. do. do. do H. ner. | 1826. |
| 307—1 307—2 307—3 308 309 309—1 309—2 310 311 312 | Carcinoma of eye, See 267-1,† Carcinoma of orbit, extirpated by Dr. Gibson, December 19, 1827, from boy,§ Hor Carcinoma of antrum highmorianum, same case, Scirrhus tumor, Scirrhus of female breast, Scirrhus of do. Do. do. Fibrous tumor, Do. do. from thigh, Do. do. | do H. do. do. do H. ner H. | 1826. |
| 307—1 307—2 307—3 308 309 309—1 309—2 310 311 312 313 | Carcinoma of eye, See 267-1,† Carcinoma of orbit, extirpated by Dr. Gibson, December 19, 1827, from boy,§ Hor Carcinoma of antrum highmorianum, same case, Scirrhus tumor, Scirrhus of do. Do. do. Fibrous tumor, Do. do. from thigh, Do. do. Do. do. P. Do. do. from side of nose, | do. H. do. do. do. H. ner. H. ner. | 1826. |
| 307—1 307—2 307—3 308 309 309—1 309—2 310 311 312 | Carcinoma of eye, See 267-1,† Carcinoma of orbit, extirpated by Dr. Gibson, December 19, 1827, from boy,§ Hor Carcinoma of antrum highmorianum, same case, Scirrhus tumor, Scirrhus of do. Do. do. from thigh, Do. do. from side of nose, Adipose tumor from labium externum of fe- | do. do. do. do. do. H. ner. H. | 1826. |
| 307—1 307—2 307—3 308 309 309—1 309—2 310 311 312 313 | Carcinoma of eye, See 267-1,† Carcinoma of orbit, extirpated by Dr. Gibson, December 19, 1827, from boy,§ Hor Carcinoma of antrum highmorianum, same case, Scirrhus tumor, Scirrhus of do. Do. do. Fibrous tumor, Do. do. from thigh, Do. do. Do. do. P. Do. do. from side of nose, | do. do. do. do. do. H. ner. H. | 1826. |

<sup>See Path. Anat., p. 208, for case.
† The numbers of these preparations were changed as pointed out.
‡ Id. p. 358.
§ Same case as A. 234-17.</sup>

| A. Homor 182 | 6. |
|---|-----|
| one 1 Encysted adipose tumor. | |
| 315—2 Tumor from shoulder, extirpated by Dr. Gibson, do. 182 | 28. |
| or Enlarged sehaceous gland, uo. | |
| 317 Cellular substance beneath ulcer, injected, do. | |
| do. do. | |
| 319—1 Ulcer of groin, with chronic inflammation | 28. |
| of iliac region, 319—2 Ulcer of finger from same patient, do. | 6 |

NATURAL HISTORY.

| А. | | P. H. | |
|-------|--|---------|-------|
| 320 | Snake, | do. | |
| 321 | Do. | do. | |
| 322 | Do. | do. | |
| 323 | Chrysalis, | | |
| 324 | Do. | do. | |
| 325 | Scorpion, | do. | |
| | Do. | do. | |
| 326 | | do. | |
| 327 | Tarantula, | do. | |
| 328 | Flying fish, | Horner. | |
| 329 | Leech, presented by Dr. Fisher, | do. | |
| 330 | Do. do. | Р. Н. | |
| 331 | Large lumbricus from dog, | do. | |
| 332 | Two large lumbrici, | | |
| 333 | Small alligator, | Horner. | |
| 333—1 | A 311 A STATE OF THE STATE OF T | do. | |
| | Chameleon, | P. H. | |
| 334 | ~ | Horner. | |
| 334—1 | | do. | 1828. |
| 334-2 | Do. | Р. Н. | |
| 335 | Winged lizard, | do. | |
| 336 | Salamander, aquatic, | | |
| 337 | Do. do. | do. | |
| 338 | Do. do. male, presented | by Dr. | 1000 |
| 000 | Tidyma | ın, do. | 1828. |

Series marked B. consisting in dried preparations.

CORROSIONS, BONES, INJECTIONS, ETC.

| В. | | | | | | |
|------|-------------------------------|-----------------|---------------|-----------|-------|-------|
| 1 | Lymphatics of head, (Italian) | | | Wi | star. | |
| 2 | Thoracic d | | do. | | do. | |
| 3 | Do. | | | | do. | |
| 4 | Do. | | do. | | do. | |
| 5 | Do. a | and lymphatic | es of pelvis, | (Italian | do. | |
| 6 | | s, superficial | | | | |
| | , I | | remity, (It | | do. | |
| 7 | Lymphatic | s, superficial, | | | , | |
| | • | | | (talian) | do. | |
| S | Do. | deep, | do. | do. | do. | |
| 9 | Do. | superficial, | of lower ex | ktremity | , | |
| | | | | (Italian) | | |
| 10 | Do. | do. | do. | do. | do. | |
| 11 | Do. | do. | do. | do. | do. | |
| 111 | Do. | do. | do. | I | P. H. | |
| 12 | Do. | do. | do. o | n a board | , | |
| | | | | W | star. | |
| 13 | Do. | do. | do. ar | nd thorac | ic | |
| | | | | duct, | do. | |
| 14 | Do. | do. | do. | do. | do. | |
| 15 | Do. | do. | do. | | do. | |
| 16 | Do. | do. | do. | | do. | |
| 17 | Do. | deep seated | , do. (I | talian) | do. | |
| 18 | Do. | internal ma | mmary, | do. | do. | |
| 19 | Lacteals of | turtle, | | | do. | |
| 19-1 | Do. of | alligator, | | Ho | rner. | 1827. |
| 192 | Do. | do. | | | do. | 66 |
| 20 | Do. | human adult | , (Italian) | W | star. | |
| 21 | Do. | infant, | | | do. | |
| 22 | Lymphatic | es of gall blad | der, | | do. | |
| 23 | Lymphatic | c gland inject | ted, | | do. | |
| 24 | Quicksilve | er injection of | hand, | | do. | |
| 25 | Dried prep | paration of cu | | | do. | |
| 26 | Do. | do. | do. | | do. | |
| 27 | Do. | do. | do. | | do. | |
| 28 | Do. | do. | do. | | do. | |
| 29 | Do. | do. | do. | | do. | |
| 29-1 | Cutis, arte | ries of, | | Ho | rner. | 1827. |
| | E | | | | | |

| В. | | | | |
|------|--------------------------------------|---------|------------|-------|
| 30 | Adult heart, injected with wax, | | Wistar. | |
| 31 | Do. do. | | do. | |
| 32 | Do. do. | | do- | |
| 33 | Do. do. | | do. | |
| 34 | Do. do. | | do. | |
| 35 | Do. do. | | do. | |
| 36 | Do. do. | | do. | |
| 37 | Do. do. | | do. | |
| 38 | Do. do. | | do. | t |
| 39 | Do. do. | | do. | |
| 40 | Do. do. | | do. | |
| 40—1 | Do. and one infant in glass, | do. | P. H. | |
| 40-2 | Do. do. | do. | do. | |
| 40-3 | Do. do. | do. | do. | t. |
| 40-4 | | | Horner. | 1830. |
| 41 | Aorta, section of, | do. | Wistar. | |
| 41-1 | | | Horner. | 1827. |
| 42 | Heart and lungs, do. ir | wax | , Wistar. | |
| 43 | Infantile heart, | do. | do. | |
| 44 | Do. | do. | do. | |
| 45 | Do. | do. | do. | |
| 46 | Do. | do. | do. | |
| 47 | Do. | do. | do. | |
| 48 | Aorta descendens, | do. | do. | |
| 481 | | | Horner. | 1830. |
| 48-2 | Do. do. | | do. | 66 |
| 48-3 | Do. do. | | do. | 66 |
| 48-4 | Do. do. | | do. | 66 |
| 49 | Heart of adult, injected with war | k, and | l cor- | |
| 10 | 210art of addition in Joseph William | rode | d, Wistar. | |
| 50 | Do. do. | | do. | |
| 51 | Do. do. | | do. | |
| 52 | Do. do. | | do. | |
| 53 | Do. do. | | do. | |
| 54 | Do. do. | | do. | |
| 55 | Do. do. | | do. | |
| 56 | Do. do. | | P. H. | |
| 57 | Do. do. | | do. | |
| 58 | Do. and lungs of sheep, of | do de | | |
| 59 | Diseased lung injected and dried | | P. H. | |
| 60 | Arteria innominata sending off thr | ree tri | | |
| | Right subclavian, arising from | | | |
| 101 | aorta, | acbte. | do. | |
| 60—2 | Anomaly of arteria innominata, | | Horner. | 1830. |
| 61 | Fœtal heart, injected with wax, | | Wistar. | 1000. |
| 611 | Do. circulation, | | do. | |
| 61-2 | Do. do. | | do. | |
| U12 | 200 | | | |

| B. | | | |
|------------|---|---------------|-------|
| 62 | Fœtal circulation, | Wistar. | |
| 63 | Do. do. | Physick. | |
| 64 | Placenta injected with wax, | Horner. | |
| 65 | Do. do. | Wistar. | |
| 651 | | P. H. | |
| 65-2 | | Dr. James. | 1830. |
| 66 | Larynx dried, | Horner. | 1000. |
| 67 | Do. do. | Wistar. | |
| 68 | Do. do. | P. H. | |
| 69 | Lung corroded after wax injection, | Wistar. | |
| 70 | Do. do. | do. | |
| 71 | Do. do. | do. | |
| 71—1 | Do. do. | do. | |
| 72 | Stomach, injected with wax, | Horner. | |
| 73 | Do. do. | Wistar. | |
| 73—1 | Do. do. | Horner. | 1825. |
| | Stomach, section of, minutely injection | eted, do. | 1827. |
| 73—3 | Œsophagus, infant, do. | do. | 1827. |
| 73—4 | Tongue and esophagus, injected, | do. | 1830. |
| 73—5 | Esophagus, do. | do. | 66 |
| 73—6 | Do. and stomach with duoder | num, do. do. | 66 |
| 73—7 | Stomach injected, | do. | 66 |
| 74 | Stomach, section of, injected with v | vax, do. | |
| 75 | Pyloric orifice, | do. | |
| 76 | Intestines, veins of injected, | do. | |
| 77 | Do. do. | do. | |
| 78 | Do. do. | do. | |
| 78—1 | Small intestines, section of, minutely | injected, do. | 1827. |
| | Mesentery, infant, do. | do. | 66 |
| 78—3 | Section of small intestinal arteries, i | injected, do. | 1830. |
| 78—4 | | do. | 66 |
| 78—5 | Peritoneum of a section of small i | intestine | |
| | with the veins injected, | do. | 66 |
| 7 9 | Valve of colon, | do. | |
| 80 | Do. do. | Wistar. | |
| 80—1 | Caput coli, minutely injected, | Horner. | 1827. |
| | Rectum, do. | do. | 66 |
| | Section of colic veins, injected, | do. | 1830. |
| 80—4 | | do. | 66 |
| | Caput coli, arteries injected, | do. | 66 |
| | Rectum, do. | do. | 66 |
| 81 | Diverticulum in small intestines, | do. | |
| 81—1 | 71 1 0 11 1 | 1 | 1000 |
| | Diverticulum of small intestine, | do. | 1830. |
| 82 | Gall bladder, | Wistar. | |
| 83 | Do. do. | do. | |

| В. | | | |
|-------|--|------------|-------|
| | Cystic duct, spiral valve of, | Horner. | 1827. |
| | Gall bladder, | do. | 1830. |
| 84 | Vena portarum, on board, | do. | 1000 |
| 85 | Liver, corrosion of, wax injection, | Wistar. | |
| 86 | Gall bladder, do. do. | do. | |
| 87 | Liver, corrosion of, do. | do. | |
| 88 | Do. do. do. | do. | |
| | Liver, infant, minutely injected, fou | r sec- | |
| | tions | s, Horner. | 1827. |
| 882 | | do. | 66 |
| 883 | Spleen, section of, and also of liver, d | lo. do. | 66 |
| 89 | Pancreas, duct of, | Wistar. | |
| 90 | Human spleen, and calf spleen, corrosi | on of, | |
| | in one glass case, | do. | |
| 91 | Ten corrosions of kidneys, in glass ca | ase, do. | |
| 911 | Vessels of kidneys on a board, | Horner. | |
| | Kidneys on a board, prepared by Dr. | Hub- | |
| | bard, | do. | 1830. |
| 92 | Kidney, corroded, | Wistar. | |
| 93 | Do. do. | do. | |
| 94 | Do. do. | do. | |
| 95 | Do. do. | do. | |
| 96 | Do. do. | do. | |
| 97 | Do. do. | do. | |
| 98 | Do. do. | do. | |
| 99 | Do. do. | do. | |
| 100 | Do. do. | do. | |
| 101 | Do. do. | do. | |
| 102 | Do. do. | do. | |
| 103 | Do. do. | do. | |
| 104 | Do. do. | do. | |
| 105 | Do. do. | do. | |
| 106 | Do. do. | do. | |
| 107 | Do. do. | do. | |
| 108 | Do. do. | do. | |
| 109 | Do. do. | do. | |
| 110 | Do. do. | do. | |
| 111 | Do. do. | do. | |
| 112 | Do. do. | do. | |
| 112—1 | Kidney, infant, ten sections of, mi | | |
| | | l, Horner. | 1827. |
| 112-2 | | plate, do. | 66 |
| 112-3 | Do. four do. do. | do. | 66 |

| n | , , | | |
|---|--------------------------------------|--------------|----------|
| B. 112-4 Glass plata holdin | ng sostions of | | |
| 112—4 Glass plate, holding. lymphatic glass | ng sections of, | utaly in- | |
| jected, | and, iniant, min | dicity in- | |
| b. kidney, | do. | | |
| c. salivary glan | | | |
| d. spleen, | do. | | |
| e. muscle, | do. | } H | . 1827. |
| f. liver, | do. | | |
| g. tongue, | do. | | |
| h. lung, | do. | 1 | |
| <i>i</i> . small intestin | | J | |
| 112-5 Salivary glands, i | nfant, on glass | , minutely | |
| | | injected, do | |
| 112-6 Thyroid gland, se | ctions do. | do. do | |
| 112-7 Lymphatic, do. | do. | do. do | . " |
| 1128 Bottle containing | | | |
| injected, of sple | | | |
| 112-9 Kidney, minutely | injected section | | |
| 113 Urinary bladder f | illed with wax, | Wistan | `• |
| 114 | . 1 | 1. | |
| | ated, | do | |
| Penis, corroded, v | | do | |
| Penis, injected, pr | | do | |
| 118 Do. | do. | do Horne | |
| 119 Do. with bla | | P. F. | |
| | tion of bladder, lder, prepared b | | |
| 119—2 Do. and blad &c., | ider, prepared b | Horne | r. 1830. |
| 120 Do. model, | | Wista | |
| 120 Do. model, | | d | |
| 122 Do. | | d | |
| 123 Do. | | d | |
| 124 Do. | | d | |
| 125 Do. | | d | |
| 126 Do. | | d | |
| 127 Do. | | d | |
| 128. Do. | | d | 0. |
| 129 Do. | | d | 0. |
| 129-1 Do. injected | by 1 | Dr. Hopkinso | n. 1832. |
| 130 Testicle, injected | | | |
| 131 Do. | do. | d | |
| 132 Do. | do. | d | 0. |
| 133 Do. | do. | d | 0. |
| 134 Do. | do. | d | 0. |
| 135 Do. | do. | d | |
| 136 Do. | do. | Horne | r. |

| B. | Testials inicated suith suitherilass | TT | |
|--|---|--|----------------|
| 137 | Testicle, injected with quicksilver, | | 1000 |
| 137 - 1 $137 - 2$ | 3 | | 1830. |
| | | do. | 66 |
| | Vesiculæ seminales, injected with mer | | |
| | Varicose testicle, injected, by Dr. Ho | | 1832. |
| 138 | Testicle, injected with quicksilver, | do. Wistar. | |
| 138—1 138—2 | | | |
| | Vesiculæ seminales, injected with quicks | ilvon do | 1827. |
| 139 | Mamma, female, do. do. | | 1027. |
| 140 | Gravid uterus, | do. | |
| 141 | Female genital organs of infant, | do. | |
| 142 | Do. do. | do. | |
| 142—1 | Do. do. adult, | Horner. | 1830. |
| 143 | Fœtal portion of placenta of cow, inje | | 1.000 |
| - 10 | and corro | | |
| 1431 | Do. do. and maternal, | | |
| 144 | Schneiderian membrane of sheep, inje | | |
| 145 | Do. do. do | | |
| 1451 | | | |
| 1452 | Schneiderian membrane, minutely inje | ected, do. | 1827. |
| 146 | Cranium, foctal, enlarged by hydrocepl | | |
| | , | Wistar. | |
| | | vv istai. | |
| 147 | Do. do. | Horner. | |
| 147 148 | | | |
| | Do. do. Adult arterial injection, Do. do. | Horner. | |
| 148 | Adult arterial injection, | Horner. Wistar. | |
| 148 149 | Adult arterial injection, Do. do. Do. do. and venous, Do. bust of do. | Horner. Wistar. do. do. P. H. | |
| 148 149 150 | Adult arterial injection, Do. do. Do. do. and venous, Do. bust of do. Boy with anomaly in ascending cava, | Horner. Wistar. do. do. P. H. made | |
| 148 149 150 150—1 151 | Adult arterial injection, Do. do. Do. do. and venous, Do. bust of do. Boy with anomaly in ascending cava, by Dr. Horner, | Horner. Wistar. do. do. P. H. made Wistar. | 1813. |
| 148 149 150 150—1 | Adult arterial injection, Do. do. Do. do. and venous, Do. bust of do. Boy with anomaly in ascending cava, | Horner. Wistar. do. do. P. H. made Wistar. odge, | |
| 148 149 150 150—1 151 | Adult arterial injection, Do. do. Do. do. and venous, Do. bust of do. Boy with anomaly in ascending cava, by Dr. Horner, Do. injected and prepared by Dr. Horner | Horner. Wistar. do. do. P. H. made Wistar. odge, Horner. | 1813. 1817. |
| 148 149 150 150—1 151 152 | Adult arterial injection, Do. do. Do. do. and venous, Do. bust of do. Boy with anomaly in ascending cava, by Dr. Horner, Do. injected and prepared by Dr. Ho | Horner. Wistar. do. do. P. H. made Wistar. odge, Horner. Wistar. | |
| 148 149 150 150—1 151 152 153 154 | Adult arterial injection, Do. do. Do. do. and venous, Do. bust of do. Boy with anomaly in ascending cava, by Dr. Horner, Do. injected and prepared by Dr. Horner, Small infant injected, Fœtus do. | Horner. Wistar. do. do. P. H. made Wistar. odge, Horner. Wistar. do. | |
| 148 149 150 150—1 151 152 153 154 155 | Adult arterial injection, Do. do. Do. do. and venous, Do. bust of do. Boy with anomaly in ascending cava, by Dr. Horner, Do. injected and prepared by Dr. Ho Small infant injected, Fœtus do. Arterial injection of head, | Horner. Wistar. do. do. P. H. made Wistar. odge, Horner. Wistar. do. do. | |
| 148 149 150 150—1 151 152 153 154 155 156 | Adult arterial injection, Do. do. Do. do. and venous, Do. bust of do. Boy with anomaly in ascending cava, by Dr. Horner, Do. injected and prepared by Dr. Horner, Small infant injected, Fœtus do. Arterial injection of head, Do. do. | Horner. Wistar. do. do. P. H. made Wistar. odge, Horner. Wistar. do. do. do. | |
| 148 149 150 150—1 151 152 153 154 155 156 157 | Adult arterial injection, Do. do. Do. do. and venous, Do. bust of do. Boy with anomaly in ascending cava, by Dr. Horner, Do. injected and prepared by Dr. Horner, Small infant injected, Fœtus do. Arterial injection of head, Do. do. Do. do. | Horner. Wistar. do. do. P. H. made Wistar. odge, Horner. Wistar. do. do. Horner. | |
| 148 149 150 150—1 151 152 153 154 155 156 157 158 | Adult arterial injection, Do. do. Do. do. and venous, Do. bust of do. Boy with anomaly in ascending cava, by Dr. Horner, Do. injected and prepared by Dr. Horner, Email infant injected, Fœtus do. Arterial injection of head, Do. do. Do. do. Do. do. | Horner. Wistar. do. do. P. H. made Wistar. odge, Horner. Wistar. do. do. Horner. Wistar. | |
| 148 149 150 150—1 151 152 153 154 155 156 157 158 159 | Adult arterial injection, Do. do. Do. do. and venous, Do. bust of do. Boy with anomaly in ascending cava, by Dr. Horner, Do. injected and prepared by Dr. Horner, Email infant injected, Fœtus do. Arterial injection of head, Do. | Horner. Wistar. do. do. P. H. made Wistar. odge, Horner. Wistar. do. do. Horner. Wistar. do. | |
| 148 149 150 150—1 151 152 153 154 155 156 157 158 159 160 | Adult arterial injection, Do. do. Do. do. and venous, Do. bust of do. Boy with anomaly in ascending cava, by Dr. Horner, Do. injected and prepared by Dr. Horner, Email infant injected, Foetus do. Arterial injection of head, Do. | Horner. Wistar. do. do. P. H. made Wistar. odge, Horner. Wistar. do. do. Horner. Wistar. do. do. | |
| 148 149 150 150—1 151 152 153 154 155 156 157 158 159 160 | Adult arterial injection, Do. do. Do. do. and venous, Do. bust of do. Boy with anomaly in ascending cava, by Dr. Horner, Do. injected and prepared by Dr. Horner, Email infant injected, Feetus do. Arterial injection of head, Do. | Horner. Wistar. do. do. P. H. made Wistar. odge, Horner. Wistar. do. do. Horner. Wistar. do. do. do. | |
| 148 149 150 150—1 151 152 153 154 155 156 157 158 159 160 | Adult arterial injection, Do. do. Do. do. and venous, Do. bust of do. Boy with anomaly in ascending cava, by Dr. Horner, Do. injected and prepared by Dr. Horner, Email infant injected, Foetus do. Arterial injection of head, Do. | Horner. Wistar. do. do. P. H. made Wistar. odge, Horner. Wistar. do. do. Horner. Wistar. do. do. | 1817. |
| 148 149 150 150—1 151 152 153 154 155 156 157 158 159 160 161 161—1 | Adult arterial injection, Do. do. Do. do. and venous, Do. bust of do. Boy with anomaly in ascending cava, by Dr. Horner, Do. injected and prepared by Dr. Horner, Email infant injected, Feetus do. Arterial injection of head, Do. Primitive carotid, serpentine curvature | Horner. Wistar. do. do. P. H. made Wistar. odge, Horner. Wistar. do. do. Horner. Wistar. do. do. Horner. Wistar. Horner. Wistar. Horner. Wistar. Horner. | 1817. 1830. |
| 148 149 150 150—1 151 152 153 154 155 156 157 158 159 160 161 161—1 | Adult arterial injection, Do. do. Do. do. and venous, Do. bust of do. Boy with anomaly in ascending cava, by Dr. Horner, Do. injected and prepared by Dr. Horner, Email infant injected, Feetus do. Arterial injection of head, Do. Primitive carotid, serpentine curvature Internal carotid, | Horner. Wistar. do. do. P. H. made Wistar. odge, Horner. Wistar. do. do. Horner. Wistar. do. do. Horner. Wistar. do. do. do. Horner. Wistar. do. do. do. | 1817. 1830. |
| 148 149 150 150—1 151 152 153 154 155 156 157 158 159 160 161 161—1 | Adult arterial injection, Do. do. Do. do. and venous, Do. bust of do. Boy with anomaly in ascending cava, by Dr. Horner, Do. injected and prepared by Dr. Horner, Email infant injected, Feetus do. Arterial injection of head, Do. Primitive carotid, serpentine curvature | Horner. Wistar. do. do. P. H. made Wistar. odge, Horner. Wistar. do. do. Horner. Wistar. do. do. Horner. Wistar. Horner. Wistar. Horner. Wistar. Horner. | 1817. 1830. |

| В. | | | | |
|------------|--|----------|------------|-------|
| 163 | Arterial injection of pelvis, | | Wistar. | |
| 164 | Do. do. | | P. H. | |
| 164—1 | Do. do. | | do. | |
| 164-2 | Do. do. | | do. | |
| 164-3 | Pelvis, (half) arterial injection | of, | do. | |
| 1644 | Pelvis, arterial injection of, by | Dr. Ho | pkinson. | 1832. |
| 165 | Arterial injection of pelvis, | | Wistar. | |
| 166 | Aorta, abdominal injection of, | | do. | |
| 167 | Do. do. | | do. | |
| 168 | Vertebral artery, | | Horner. | |
| 169 | Do. do. | | do. | |
| | Willis, circle of, on board, | | do. | 1827. |
| 1692 | Do. do. | | do. | 66 |
| 1693 | Tongue, arteries of, | | do. | 66 |
| 169—4 | Tongue, infant, transverse sec | tion min | | 66 |
| | injected, and fixed on glass p | | do. | 66 |
| 169—5 | | io. | do. | 66 |
| 1696 | | | do. | |
| | Musculus triceps suræ, minute | injectio | | 1832. |
| 169—8 | | 3. | do. | 66 |
| 169-9 | | do. | do. do. | 66 |
| 169-10 | | do. | do. | 66 |
| 169-11 | Do. deltoides, | do. | do. | 66 |
| 169-12 | Do. do. | do. | do. | 66 |
| 169-13 | Do. pectoralis major, Do. biceps flexor cruris, | do. | do. | 66 |
| 169-14 | 1 | do. | do. | 66 |
| 169-15 | Do. biceps flexor cubiti, Do. do. | do. | do. | 66 |
| 169-16 | | do. | do. | 66 |
| 169-17 | | uo. | Wistar. | |
| 170 | Ophthalmic artery, Eyelids and lachrymal gland, | do. | Horner. | 1832. |
| 170-1 | Arterial injection of lower ext | | Wistar. | 1002. |
| 171 172 | Do. do. | | do. | |
| 173 | Do. popliteal, | · | Р. Н. | |
| 174 | Do. lower extremity, | | Wistar. | |
| 175 | Do. do. | | do. | |
| 176 | Do. foot, | | Horner. | |
| 177 | Do. lower extremity, | | Wistar. | |
| 178 | Do. foot, | | Р. Н. | |
| 179 | Do. lower extremity, | | Wistar. | |
| 180 | Do. do. | | do. | |
| 181 | Do. do. | | do. | |
| 182 | Do. do. | | do. | |
| 182—1 | Lower extremities, arteries of | • | Horner. | 1830. |
| 182—2 | Do. do. | , | do. | 66 |
| 183 | Arterial injection, upper extre | emity. | Wistar. | |
| 100 | Tit torial injustion, apper can | ,,,,, | | |

| В. | | | | |
|-------|-----------|-----------------------------|---------------|-------|
| 183—1 | Upper e | extremity with thorax, arte | eries of, | |
| | 1.1 | • | Horner. | 1830. |
| 1832 | Do. | do. | do. | 66 |
| 183-3 | Upper e | xtremity, arteries of, | do. | 66 |
| 183-4 | | do. | do. | 66 |
| 1835 | Do. | do. | do. | 66 |
| 184 | Arterial | injection, upper extremity, | Wistar. | |
| 185 | Do. | do. | do. | |
| 186 | Do. | do. | do. | |
| 187 | Do. | do. | do. | |
| 188 | Do. | do. | do. | |
| 188-1 | Do. | do. | do. | |
| 188-2 | Do. | do. | do. | • |
| 189 | Do. | do. | do. | |
| 190 | Do. | hand, | Horner. | |
| 191 | Do. | upper extremity, | Wistar. | |
| 192 | Do. | do. | do. | |
| 193 | Do. | do. | do. | |
| 194 | Do. | do. | do. | |
| 194-1 | Arterial | injection of upper extre | mity, in | |
| | which | the brachial artery had be | en taken | |
| | up at | the elbow joint, | P. H. | |
| 194-2 | Spine, in | nfant, minutely injected, | Horner. | 1827. |
| 1943 | Thorax, | infant, side of, do. | do. | 66 |
| 194-4 | | do. | do. | 66 |
| 195 | Injection | n of heart and upper extrem | nity, Wistar. | |
| | | mammary artery, | P. H. | |
| 195-2 | Mamma | ry artery, internal, | Horner. | 1827. |
| 195-3 | | do. | do. | 1830. |
| 195-4 | Do. | do. | do. | 66 |
| 195—5 | Do. | do. | do. | 66 |

BONES.

| В. | | |
|-------|--|-------|
| 196 | Artificial skeleton of a Cherokee Indian, | |
| | who fought under General Jackson, at the | |
| | battle of the Horse Shoe, disinterred in | |
| | Virginia, where he died, in 1822, by Dr. | |
| | Horner, Horner. | |
| 196-1 | Skeleton of North American Indian, disar- | |
| | ticulated, presented by Dr. Perrin Barker. | 1825. |
| 196-2 | Artificial skeleton from Paris, | 1832. |
| | | |

| В. | | | | | | |
|----------------|----------|------------|----------|------------------|-----------|-------|
| | Natural | skeletor | of a m | an who had lo | st the | |
| | | | | mities from rh | | |
| | tism, | | 01.01.0 | | Horner. | 1832. |
| 197 | | adult sk | eleton. | | Wistar. | 100% |
| | | | | xtremity in i | | |
| 10. | I CITOSU | | | etion of, | Horner. | 1830. |
| 197—2 | Do. | low | | | do. | 66 |
| | | | | | | |
| 1973 | | | | in lower extr | | 66 |
| 107 4 | | | | ection of, | do. | ••• |
| 197-4 | 1 endo | icuillis o | i a snee | p, re-united aft | er ar- | 100 |
| 1.00 | tincia | I aivisioi | ı, by Di | R. L. Fearn | , do. | 1827. |
| 198 | Artincia | u skelet | on from | n Paris, fron | | |
| | | | | | . Dorsey. | 1819. |
| 198—1 | Do. | do. | | from Paris, | | |
| 198—2 | Do. | do. | femal | | | |
| 198—3 | Natural | skeletor | of an l | | Horner. | 1830. |
| 199 | Natural | skeletor | of fœtu | s, nine months | s, pre- | |
| | | | pai | red by Dr. Irv | ine, do. | |
| 200 | Do. | | do. | seven month | | |
| 201 | Do. | | do. | five months, | | |
| 2011 | Do. | | do. | six months, | P. H. | |
| 202 | Bones o | f hand o | n a boar | | Horner. | |
| 203 | Do. | do. | | | do. | |
| 204 | Do. | foot | do. | | do. | |
| 205 | do. | do. | do. | | do. | |
| 205-1 | | nowing to | | f hones. | | |
| 205—2 | Do. | young | | 2 00 | | |
| 205—3 | Do. | | | skeleton. | | |
| 205-4 | Do. | do. | spine. | | | |
| 205-5 | Do. | do. | pelvis | | | |
| 2056 | | do. | thoras | | | |
| 2057 | Do. | do. | head. | ۲. | | |
| | | | | | | |
| 2058 | Do. | do. | do. | | | |
| 205-9 | Do. | do. | do. | | | |
| 205-10 | Do. | do. | do، | | | |
| 205-11 | Do. | do. | do. | | | |
| 205–12 | Do، | do. | lower | jaws. | | |
| 205–1 3 | Do. | do. | teeth. | | | |
| 205-14 | Do. | do. | should | ers. | • | |
| 205-15 | Do. | do. | upper | extremities. | | |
| 205-16 | Do. | do. | hands. | | | |
| 205-17 | Do. | do. | lower | extremities. | | |
| 205-18 | Do. | do. | feet. | | | |
| | Cranium | , adult. | | | Wistar. | |
| 207 | | Do. | | | Horner. | |
| 208 | | Do. | | | do | |
| 300 | F | | | | 407 | |
| | • | | | | | |

| В. | | | | |
|--------|-------------------------|--------------|--------------------|-------|
| | Cranium, adult, | | Horner- | |
| 210 | Do. | | do. | |
| 211 | Do. | | Wistar. | 100 |
| 212 | Do. | | Horner. | 161 |
| 213 | Do. | | do. | , . |
| 214 | Do. | | do. | |
| 215 | Do. | | do. | |
| 215-1 | Cranium of infant | 7 | do. do. | |
| 215-2 | Do. do. | | do. | |
| 215-3 | Do. do. | | do. | |
| 215-4 | Do. do. | | do. | |
| 215-5 | Do. do. | . 1 | | |
| 215-6 | French cranium, | separated, | presented by | 1829. |
| | Dr. Samuel F. | | Horner. | 1020, |
| 216 | Cranium of adult, | • | do. | |
| 217 | Do. do. | | *** | |
| 217—1 | Cranium of India | n from south | -West coast of | |
| | Peru, presente | d by Dr. Cor | to Dr. Physick. | |
| | ~ | do. | do. | |
| 217—2 | Do. | do. | do. | |
| 217—3 | Do. | do. | do. | |
| 217—4 | Do. | do. | do. | |
| 2175 | Do. | do. | do. | |
| 2176 | Do. | do. | do. | |
| 217-7 | Do. | do. | do. | |
| .217-8 | Do. | do. | do. | |
| 217-9 | Do. | do. | do. | |
| 217-10 | Do. Cranium of North | | -0 | |
| 217-11 | Datas Care G | oloopda Ky | , from Dr. Harlan. | 1826. |
| 01# 10 | Cranium of Hind | loo | do. | 66 |
| | Do. New | Zealander. | presented by | |
| 217-13 | D0. 116W | 2. Caramacry | Dr. T. Harris. | 1827. |
| 217-14 | Do. Chin | ese, (young) | Horner. | 66 |
| 017 15 | Peruvian cranium | n. from Tem | ole of Sun, pre- | |
| 217-10 | sented by Con | nmodore Hul | 1, | 1828. |
| 217-16 | Chinese cranium | from Dr. Js. | Bradford, Horner. | 1830. |
| 217-17 | Cranium of Hen | ry Carr, kid | napper, &c. do. | 66 |
| 917-18 | Head of a New | Zealander, b | y Dr. Malone, | |
| 217-10 | U. S. N., | , | do. | 66 |
| 218 | Model of sinuse | s of brain, | Wistar. | |
| 219 | Processes of dur | | do. | |
| 220 | Do. | do. | do. | |
| 221 | Do. | do. | do. | |
| 221—1 | 70 | do. | Horner. | 1830. |
| 222 | Female pelvis, | | do. | |
| ANN | | | | |

| ooo Dala 1 ' 11' . IN' | |
|---|-----|
| 223 Female pelvis, natural ligaments, Wistar. | |
| | 30. |
| | 6 |
| 223—3 Male do. right side do. do. | 6 |
| | 6 |
| | 6 |
| 224 Female pelvis, Wistar. | |
| 225 Do. do. do. | |
| 226 Male pelvis, do. | |
| 227 Female pelvis, do. | |
| 228 Do. do. vertical section, Horner. | |
| 228—1 Do. do. do. do. | |
| 229 Do. do. very large, Wistar. | |
| 230 Do. do. deformed, do. | |
| 231 Do. do. very contracted, do. | |
| 232 Fætal cranium, do. | |
| 233 Do. do. do. | |
| 234 Do. do. Horner. | |
| 235 Do. do. do. | |
| 236 Do. do. do. | |
| 237 Do. do. do. | |
| 238 Do. do. do. | |
| 239 Do. section, do. | |
| 240 Do. do. do. | |
| 241 Do. do. do. | |
| 242 Do. do. do. | |

DISEASED BONES.

| В. | | | |
|-------|-------------|---------------------------|-------------|
| 243 | Os humeri | with spines growing from | it, Wistar. |
| 244 | Do. | do. | do. |
| 245 | Ulna | do. | do. |
| 246 | Do. | do. | do. |
| 247 | Os femoris | do. | do. |
| 247-1 | Do. | do. | do. |
| 248 | Do. | do. | do. |
| 249 | Tibia | do. | do. |
| 250 | Do. | do. | do. |
| 251 | Fibula | d o. | do. |
| 252 | Do. | do. | do. |
| | All the abo | ve belonged to one set or | skeleton. |
| 253 | | with a spine on it. | Horner. |

| B. 254 | 0 | | | | | |
|-----------|-------------|-------------|---------------|--------------|-----------|-------|
| 234 | Os innoi | minatu | m with spi | ne on ven | ter of | |
| 0.55 | D. | | ilium, | | Horner. | |
| 255 | Do. | | tuber on | do. | do. | |
| 256 | Us temor | is unu | sually thin a | ind brittle, | Wistar. | |
| 256— | Do. | | do. | | do. | |
| 257 | Do. | | do. | | do. | |
| 257— | | | d o. | | do. | |
| 258 | Do. ver | y heav | y and ivory | like, | do. | |
| 258—1 | Do. | - | do. | Í | do. | |
| 259 | Tibia | | do. | | do. | |
| 259-1 | Do. | | do. | | do. | |
| 260 | Do. dist | orted. | (Cyrtosis R | achia) | P. H. | |
| 261 | | do. | do. | ucinaj | do. | |
| 262 | W2 | do. | do. | | Wistar. | |
| 263 | | d o. | do. | | | |
| 264 | Caries of | | uu. | | do. | |
| | Do of or | ntmin | | C D | Horner. | |
| 265 | Comica of | ntrum i | highmorianı | im, from Di | | 1826. |
| 266 | Caries of | | | | Wistar. | |
| | Do. | | us, commen | cing, | do. | |
| 267 | Do. | do. | | | do. | |
| 2671 | Do. | do. | | | do. | |
| 268 | Do. | do. | | | do. | |
| 269 | Do. | fem | ur, | | do. | |
| 270 | Do. | do. | | | do. | |
| 270—1 | Do. | do. | | | do. | |
| 271 | Do. | do. | | | do. | |
| 271-1 | Do. | do. | | | do. | |
| 272 | Do. | do. | | | do. | |
| 272-1 | Do. | do. | | | do. | |
| 273 | Do. | do. | | | | |
| 274 | Do. | tibia | | | do. | |
| 275 | Do. | do. | , | | do. | |
| 276 | Do. | do. | | | do. | |
| | Exfoliatio | uo. | 411.1. | | do. | |
| 277 | Caries of | epul- | n tibia, | | Horner. | 1830. |
| 278 | Do. | | | | Wistar. | |
| 279 | | do. | | | do. | |
| 280 | Do. | do. | | | do. | |
| | Do. | do. | | | do. | |
| 281 | Do. | do. | | | do. | |
| 281—1 | Do. | do. | | | do. | |
| 282 | ~ . | | | | | |
| 283 | Caries of s | | | Dr. I | Physick. | |
| 283—1 | Do. | lo. pre | sented by | Dr. R. M. I |)un- | |
| | | | | | Horner. | 1830. |
| 284 | Fracture o | of verte | ebra, | | Coates. | 1030, |
| 285 | Caries of s | pine. | , | D1. | Wistar. | |
| | | 1 | | | vv istar. | |

| В. | | | |
|-------|---|--------------------|------|
| 286 | Caries of spine, | Horner. | |
| 287 | Necrosis of femur, | Wistar. | |
| 287-1 | 200 | do. | |
| 288 | Do. of tibia, | Dr. Physick. | |
| 289 | Exfoliation at end of tibia, | . Wistar. | |
| 290 | Do. do. | do. | |
| 291 | Derive | | |
| 292 | Exfoliation at end of tibia, | do. | |
| 293 | Do. fibula, | do. | |
| 294 | Do. do. | do. | |
| 295 | Osseous granulations from tibia, | do. | |
| 2951 | 40. | do. | |
| 296 | Depression of cranium, | Horner. | |
| 296-1 | | do. | |
| 290—2 | Old sabre cut on the head,* | do. | |
| 2903 | Six fractured ribs on a board, | Wistar. | |
| 290-4 | Rib imperfectly ossified, | Horner. | |
| 290-0 | Clavicle broken, and united, | Wistar. | |
| 290-0 | Os humeri of turkey broken, do. | do. | |
| 290-1 | Cranium of a Negro killed by a sta | ib in the | |
| | forehead, presented by Dr. L. G. | Wynn, | |
| 297 | Hamana Carata al al al al | Horner. | 1830 |
| 298 | Humerus fractured, and united, Ulna do. do. | do. | |
| 299 | | Wistar. | |
| 300 | Radius fractured, do. | do. | |
| | | Horner. | |
| 3011 | Ununited fractured neck of os femo | | 1000 |
| 302) | Scaphoides of wrist fractured, | Horner. | 1826 |
| 302 | One preparation of ununited fractu | rea / D. H. | |
| 303 | neck of femur, of twenty days sta | nd- P. H. | |
| 304 | ing, | , | |
| 305 | Do. do. | J. | |
| 306 | D0. 00. | do. | |
| 307 | Do. do. | 1X7: _4 | |
| 308 | Femur fractured, | Wistar. | |
| 309 | Do. do. | Horner. Wistar. | |
| 309-1 | Do. do. | | |
| 310 | Do. do. | do. | |
| 311 | Do. do. | do. | |
| 312 | Do. amputated, rounded at the end | do. | |
| 313 | Do. with artificial joint, from gun-sl | , do. | |
| UID | ture, taken from a British soldier | ot Buf | |
| | falo, after amputation, 1814, by D | at Dur- | |
| | and, after amputation, 1814, by D | | |
| | | Horner, | |

* See Path. Anat., p. 362, for case.

| В. | | | |
|--------------------------|--|----------|-------|
| | Upper extremity of os femoris, taken for | rom | |
| 010 1 | a seaman in Walnut Street Prison, v | | |
| | was wounded in the hip on board | | |
| | Wasp, 1814,* | Horner. | 1830. |
| 314 3 15 3 | One preparation, fractured tibia, | Wistar. | |
| 316 | Do. do. | do. | |
| 317 | Do. do. | do. | |
| 318 | Do. do. | do. | |
| 3197 | Do. do. | do. | |
| 320 \$ | 100. 40. | | |
| 321 | Fibula fractured, | do. | |
| 322 | Do. do. | do. | |
| 323 | Board, holding anchylosis of knee, of an | kle, | |
| 000 1 | of wrist, and of tibio fibular articulati | on, ao. | |
| 323—1 | Anchylosis of knee, (prepared by Dr. H | Horner. | 1830. |
| 324 | Anchylosis of tibia with fibula, | Wistar. | 1000. |
| 325 | Do. do. do. | do. | |
| 326 | Do. do. do. | do. | |
| 327 | Do. sternum with first rib, | do. | |
| 328 | Do. vertebræ of a horse, | do. | |
| 329 | Do. human lumbar vertebræ, | do. | |
| 330 | Do. sacrum and last vertebræ, | do. | |
| 331 | Do. do. do. | do. | |
| 332 | Do. of sacrum with innominatum, | Horner. | |
| 333 | Do. do. do. | do. | |
| 333—1 | Four specimens of ossification in larynx | | |
| 334 | Os innominatum got up from Hussar sl | | |
| | of war, sunk in the East River du | P. H. | |
| 335 | Revolution, Board containing fourteen specimens of b | | |
| 333 | from the field of Waterloo, 1821, by | Horner | |
| 3351 | Board, 1st column, bones from Bridgewa | | |
| | from Dr. 1 | | |
| | 2d do. bullets from Waterloo, | Horner. | |
| | 3d do. do. from patients in | P. H. | |
| | 3d do. temporal bone from the c | | |
| | combs of Rome, supposed to | | |
| | 1600 years old, presented by | | |
| 0.00 | Dr. R. E. (| | 1822. |
| 336 | Inflammation of periosteum of tibia of | | |
| 337 | key, Dr. F Do. articular extremities of femur, | | |
| 001 | Do. articular extremities of femal, | Tristar. | |

^{*} See Path. Anat., p. 125, for dissection.

| В. | | | | |
|-------|---------------------------|-----------|------------|---------|
| 338 | Inflammation of articul | ar extrei | mities of | |
| | | | tibia, W | istar. |
| 339 | Do. | do. | | |
| 340 | Do. | do. | | |
| 341 | Do. | do. | radius | do. |
| 342 | Hip disease in infant, or | n board, | V | listar. |
| | Do. adult, o | | H | |
| 343 | Inflammation in acetabu | lum, | W | istar. |
| 344 | Artificial acetabulum fro | om disloc | ation, | do. |
| 345 | Do. do. | ć | lo. H | orner. |
| 346 | Do. head of humerus f | rom d | lo. | do. |
| 347 | Os humeri of dog, joint | | | |
| | | | Dr. J. R. | Coxe. |
| 348 | Exostosis of os femoris, | , | | P. H. |
| 349 | Do. do. of shee | | | |
| 350 | Spina ventosa of radius, | | | |
| 351 | Deficient ossification in | cranium | of infant, | do. |
| 352 | Scrofulous exostosis of | vertebræ | , | do. |
| 352-1 | Unusual conformation of | of sternu | m, | do. |

CALCULI.

| | CALCULI. |
|-----|---|
| В. | |
| 353 | Glass bell, containing calculus of bladder, |
| | No. 1, P. H. |
| 354 | Glass bell, containing do. do. No.2, do. |
| 355 | Do. containing calculi of bladder, mark- |
| 500 | ed Nos. 3, 4, 5, 6, do. |
| | No. 3 was extracted from John Brown, |
| | |
| | aged 23, weight 1 oz. 9ii. 8 gr.—ope- |
| | ration performed by Dr. Physick, No- |
| | vember 23d, 1811, in less than three |
| | minutes. do. |
| | No. 4.—Extracted by Dr. Physick, and |
| | given to Hospital. do. |
| | No. 5.—Taken from John Felt. do. |
| | No. 6.—Extracted, July 22d, 1818, by |
| | Dr. Parrish, in less than two minutes, |
| | from Isabella Berry, aged nine years, |
| | weight 3iii. 2 gr. do. |
| | |
| 356 | Glass bell, containing calculi of bladder, |
| | marked 7, 8a, 8b, P. H. |
| | Extracted, November 17th, 1810, from |
| | George Wall, by Dr. Physick, weight |
| | 1 oz. 3 9 10 gr. do. |
| | I OZ J J TO gi. do. |

| B. | | |
|-------------|---|-----|
| 357 | Glass bell, containing calculus of bladder, | |
| | marked No. 9, P. H. | |
| | Taken from patient named John Shaw, | |
| | after death. | |
| 250 | | |
| 35 8 | Glass bell, containing calculi of bladder, | |
| | marked Nos. 10, 11, P. H. | |
| | No. 10, taken from | |
| | | |
| | No. 11, taken from bladder of rat, by | |
| | J. Bishop. | |
| 359 | Glass bell, containing calculi, Nos. 12, 13, W. | |
| | No. 12. Salivary from sublingual duct | |
| | of a horse. | |
| | No. 13. Unknown. | |
| 359-1 | Calculus taken from urinary bladder of a | |
| | patient at Alms-House, after death, Horner. | 183 |
| 3592 | Calculus discharged per anum from a horse, | 100 |
| 000 · · ~ | presented by R. Maris, | 100 |
| 2502 | Calculus found in uterus of cow, from Dr. James. | 182 |
| | Class hall containing actions of the little states. | 183 |
| 360 | Glass bell, containing urinary calculi, mark- | |
| | ed Nos. 14, 15, Horner. | |
| | No. 14. Extracted by Dr. Physick, do. | |
| | No. 15. Do. do. do. | |
| 3601 | Glass bell, containing an urinary calculus, | |
| | marked 16, cut from a boy in 1824, by | |
| | Dr. Physick, do. | |
| | marked 17, taken from a man of 64, it | |
| | belongs to the bladder No. 139-2, do. | |
| | marked 18, cut from a man, of 83 years, | |
| | by Dr. Horner, June, 1825, belongs to | |
| | preparation 139—6, do. | |
| 3602 | Glass bell, containing ossifications, do. | |
| | No. 1. Of knee joint, cut out by Dr. Phy- | |
| | sick. | |
| | No. 2. Of shoulder joint, found in dis- | |
| | | |
| | No. 2 Of player and in 1818 | |
| 361 | No. 3. Of pleura, got in 1818. | |
| 301 | Glass bell, containing biliary calculi, mark- | |
| | ed 16, 17, 18. | |
| | No. 16. Horner. | |
| | Nos. 17, 18. Taken from the gall bladder, | |
| | after death, by Dr. Physick, from a | |
| | patient, do. | |
| 361-1 | Glass bell, containing several biliary calculi, | |
| | discharged per anum, from a female, pre- | |
| | sented by Dr. Dewees, do. | |

| В. | | | | | |
|-------|------------|----------|-----------------|------------|-------|
| 361-2 | Biliary of | calculi, | discharged near | umbilicus, | |
| | presen | ted by | Dr. S. Tucker, | Horner. | |
| | Biliary o | ealculi, | , | do. | 1830. |
| 361—4 | Do. | do. | | do. | |
| 361—5 | Do. | do. | | do. | |
| 361—6 | Do. | do. | | do. | |

COMPARATIVE ANATOMY AND NATURAL HISTORY.

----- .

| В. | | | |
|-------|-------------------------------|-------------------|-------|
| 362 | Coral, | Horner. | |
| 363 | Jaws of a shark, | Dr. Chapman. | |
| 364 | Do. do. | Р. Н. | |
| 365 | Cranium of rock fish, | Horner. | |
| 365-1 | Head of a porpoise, | do. | 1830. |
| 366 | Upper jaw-bones of a fish, (s | | |
| 367 | Cranium of a sheep, | Horner. | |
| 367-1 | Do. of a young deer, | do. | |
| 368 | Do. of a large dog, | do. | |
| 369 | Do. of a small dog, | Р. Н. | |
| 370 | Do. of a cat, | do. | |
| 371 | Do. do. | Horner. | |
| 372 | Do. of a beaver, | Wistar. | |
| 373 | Do. of a martin, | do. | |
| 374 | Do. of a rabbit, | Horner. | |
| 375 | Bone of penis of raccoon, | Wistar. | |
| 375-1 | | from Dr. Chapman. | |
| 376 | South American lizard, | Wistar. | |
| 377 | Heart of a large dog, | do. | |
| 378 | Do. of a panther, | do. | |
| 379 | Do. of a sea turtle, | do. | |
| 380 | Do. of a cat, | do. | |
| 381 | Do. do. | do. | |
| 382 | Bull frog injected, | do. | |
| 383 | Piece of turtle's lung, | do. | |
| 384 | Do. do. | do. | |
| 385 | Do. do. | do. | |
| 386 | Trachea of bullock, | do. | |
| 387 | Larynx of do. | do. | |
| 388 | Cat, natural skeleton of, | do. | |
| 389 | Squirrel do. | do. | |
| 389-1 | Head of a squirrel, | Horner. | 1830. |
| | G | | |

| T D. | | |
|-------------|--|-------|
| В. | Manage material absolution of propored by Dr | |
| 390 | Mouse, natural skeleton of, prepared by Dr. J. R. Barton, Wistar. | |
| 390—1 | Natural skeleton of bat, from Dr. Ruschenberger. | |
| 391 | Duck, natural skeleton of, Wistar. | |
| 392 | Chicken do. do. | |
| | Natural skeleton of a fœtal pig, coloured in | |
| | utero by feeding the mother on madder, | |
| | presented by Dr. Muzzy, Horner. | 1830. |
| 393 | Monkey injected, Wistar. | |
| 394 | Do. natural skeleton of, Horner. | |
| 394—1 | Do. head of, presented by Dr. Bradford. | |
| 3942 | | |
| | Black bear, natural skeleton of, Horner. | |
| 395 | Mastodon, lower jaw of, Wistar. | |
| 396 | Head of American deer, P. H. | |
| 397 | Box of insects, presented by Dr. Rodrigue, | 1830. |
| 398 | Do. do. do. | 66 |
| 399 | Snout of a saw-fish, presented by | |
| | Dr. J. K. Mitchell, | 1829. |
| 400 | Do. do. Mr. James Truet, | 1830. |
| 401 | Deformed kitten, Dr. J. K. Mitchell, | 1832. |
| | A cabinet of insects exhibiting one thousand | |
| | and fifty-seven species, from Russia, Fin- | |
| | land, Siberia, Caucasus, Sweden, and | |
| | Lapland, some of which are very rare. | 1832. |
| | A cabinet of insects presented by Doctor | |
| | M'Murtrie, containing about 400 species, | 6.6 |
| | A collection of fossil shells and remains, 200 | |
| | specimens, | 1830. |
| | 200 specimens in mineralogy, | 66 |
| | do. geology, | 66 |
| | 36 models of the various forms of crystallization, | 66 |
| | 50 precious stones, | 66 |

MISCELLANEOUS ARTICLES.

| C. | |
|----|--|
| 1 | Letter from Washington (General) of July |
| | 1794, Horner. |
| 2 | Table of temperatures. |
| 3 | Venereal ulcer, drawing of, from Ab. Col- |
| | les, Esq., |
| 4 | Pistol got at Waterloo in 1821, from the |
| | field of battle: obtained from La Costa, the |
| | peasant who guided Buonaparte, do. |
| 5 | · · |
| 6 | Instrument for examining the meatus audi- |
| _ | torius externus, invented by Dr. Fisher, |
| | of Boston, do. |
| 7 | Stamp put upon the necks of infants re- |
| • | ceived at the Foundling Hospital in Paris, do. |
| | A collection of splints and other apparatus, |
| | remarkably well prepared by the late Dr. |
| | Balfour, of Norfolk, Virginia, presented |
| | by his son, Dr. Eleazer Balfour. |
| 8 | Model for illustrating muscular action, |
| O | D. D. B. Coddard |



